Sistema Circulatório II



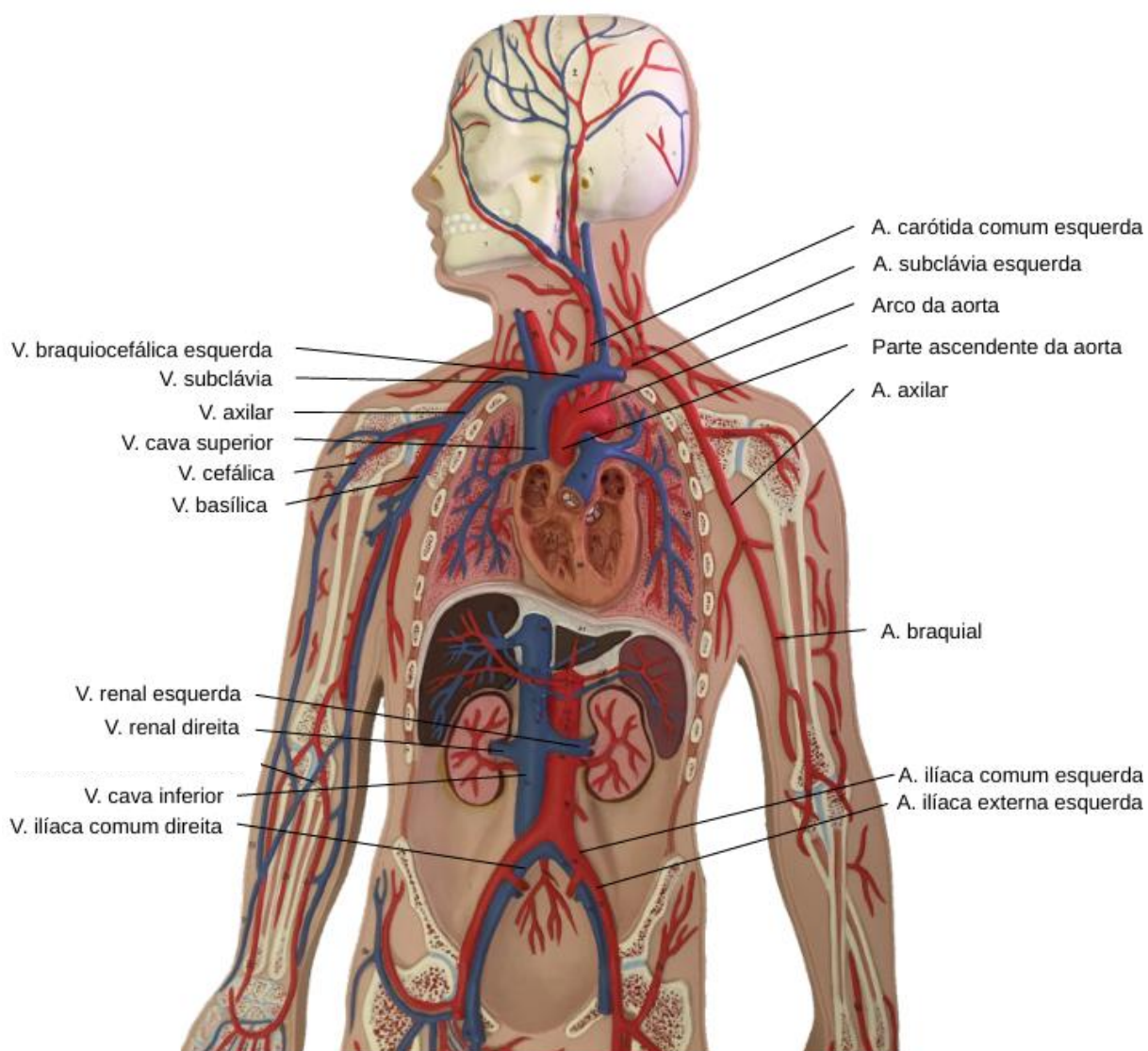

Vista anterior

Membros Superiores

Artéria Aorta



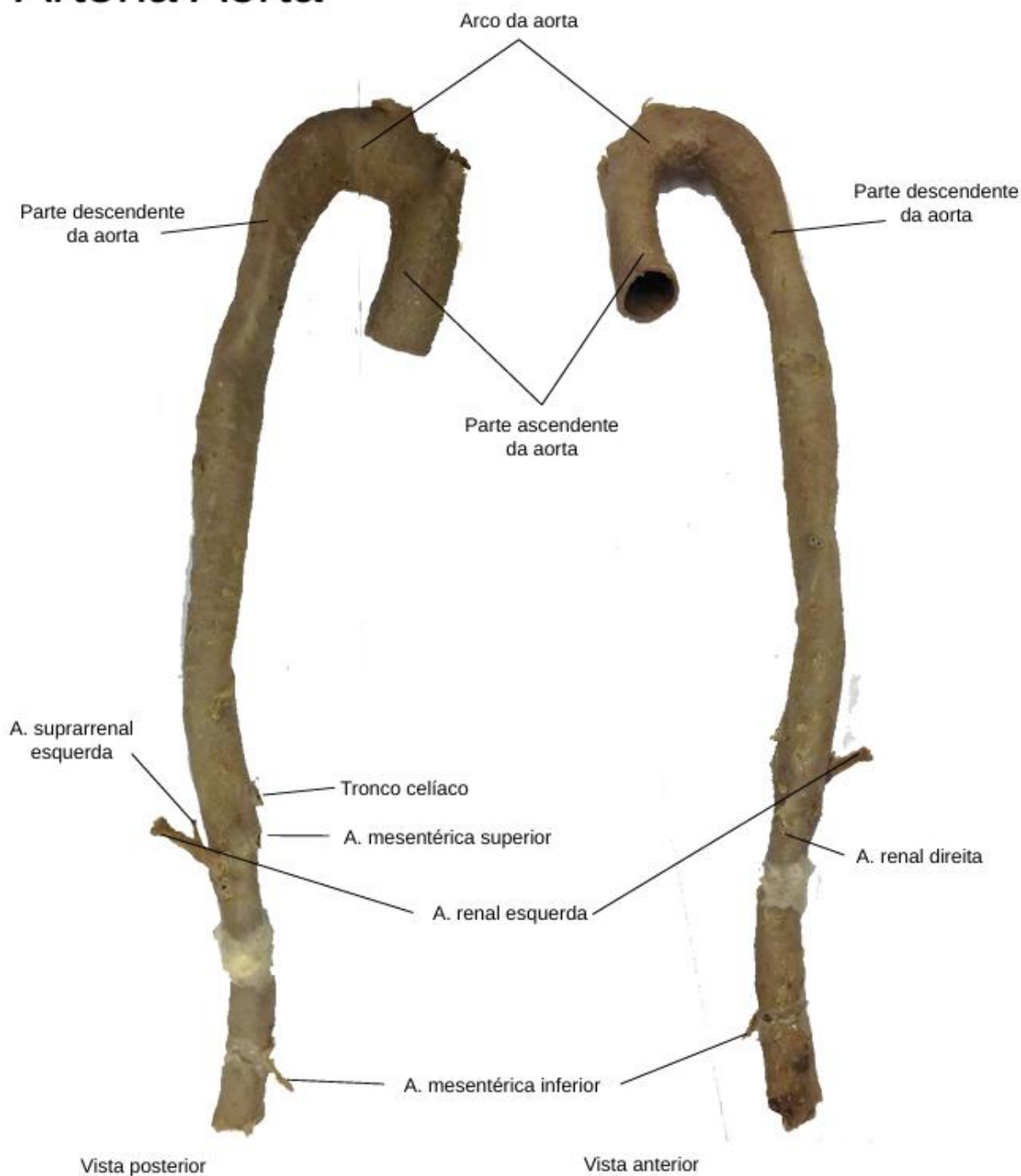

CENTRO UNIVERSITÁRIO
SÃO CAMILO

ARTÉRIAS



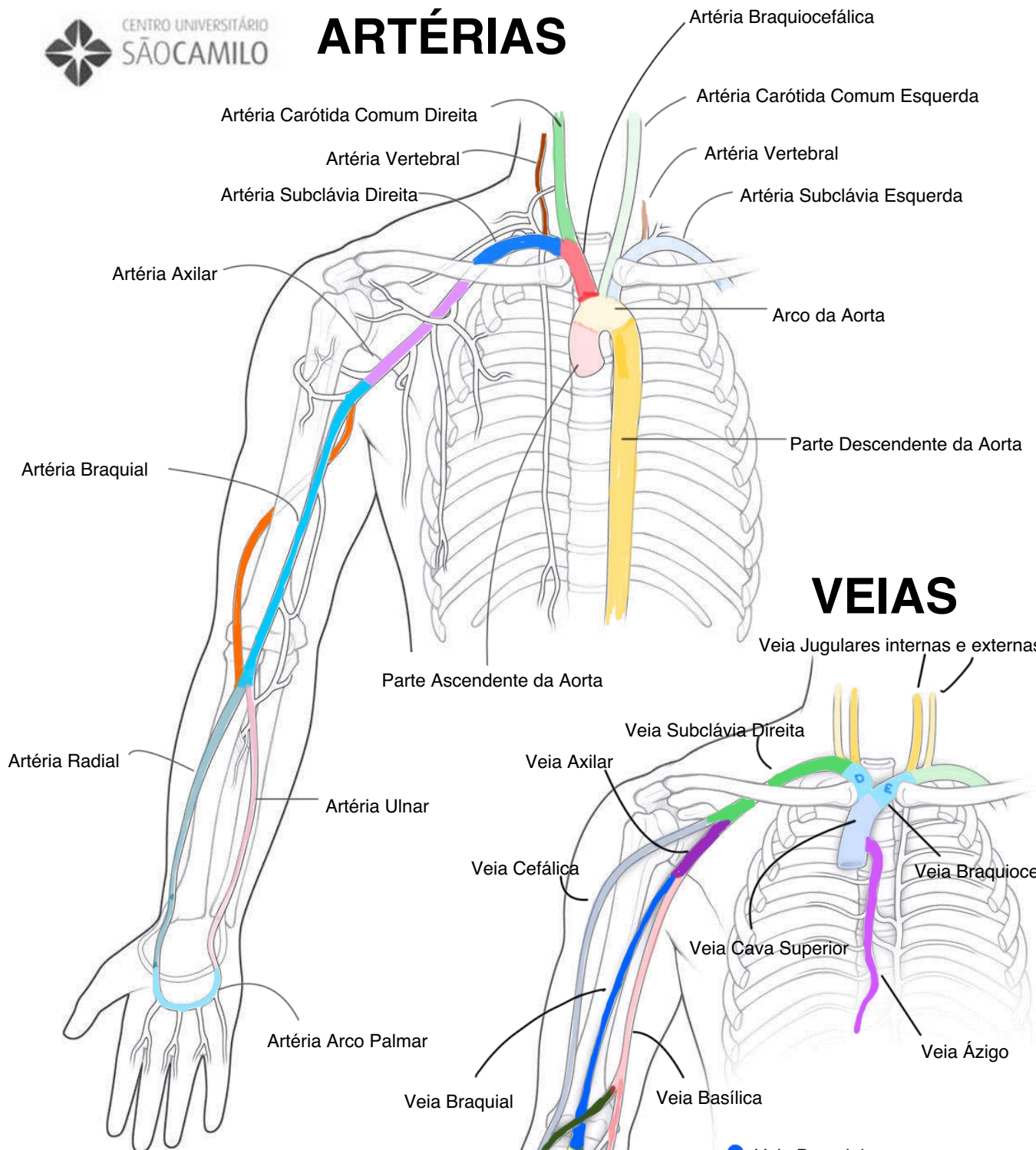

VEIAS



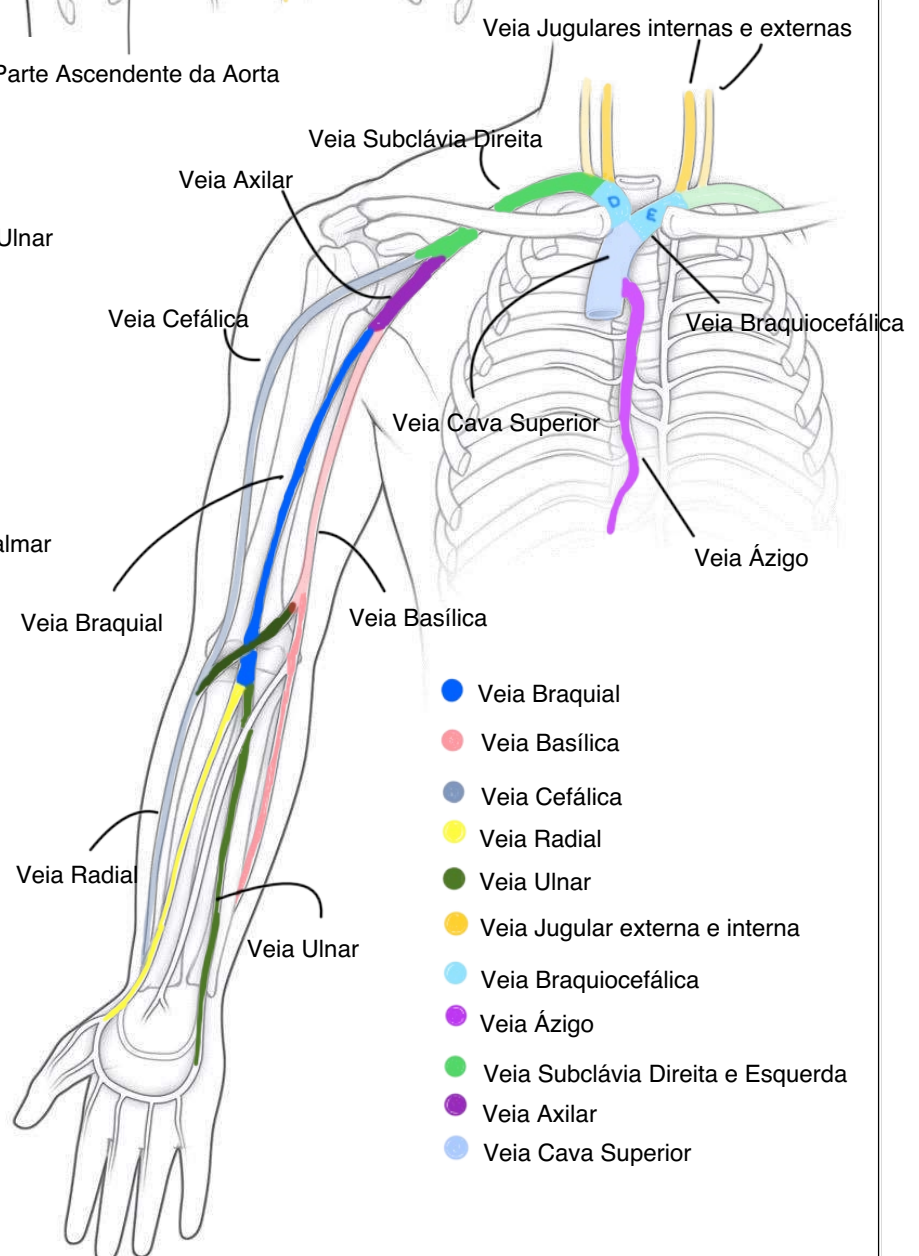

ARTÉRIAS E VEIAS

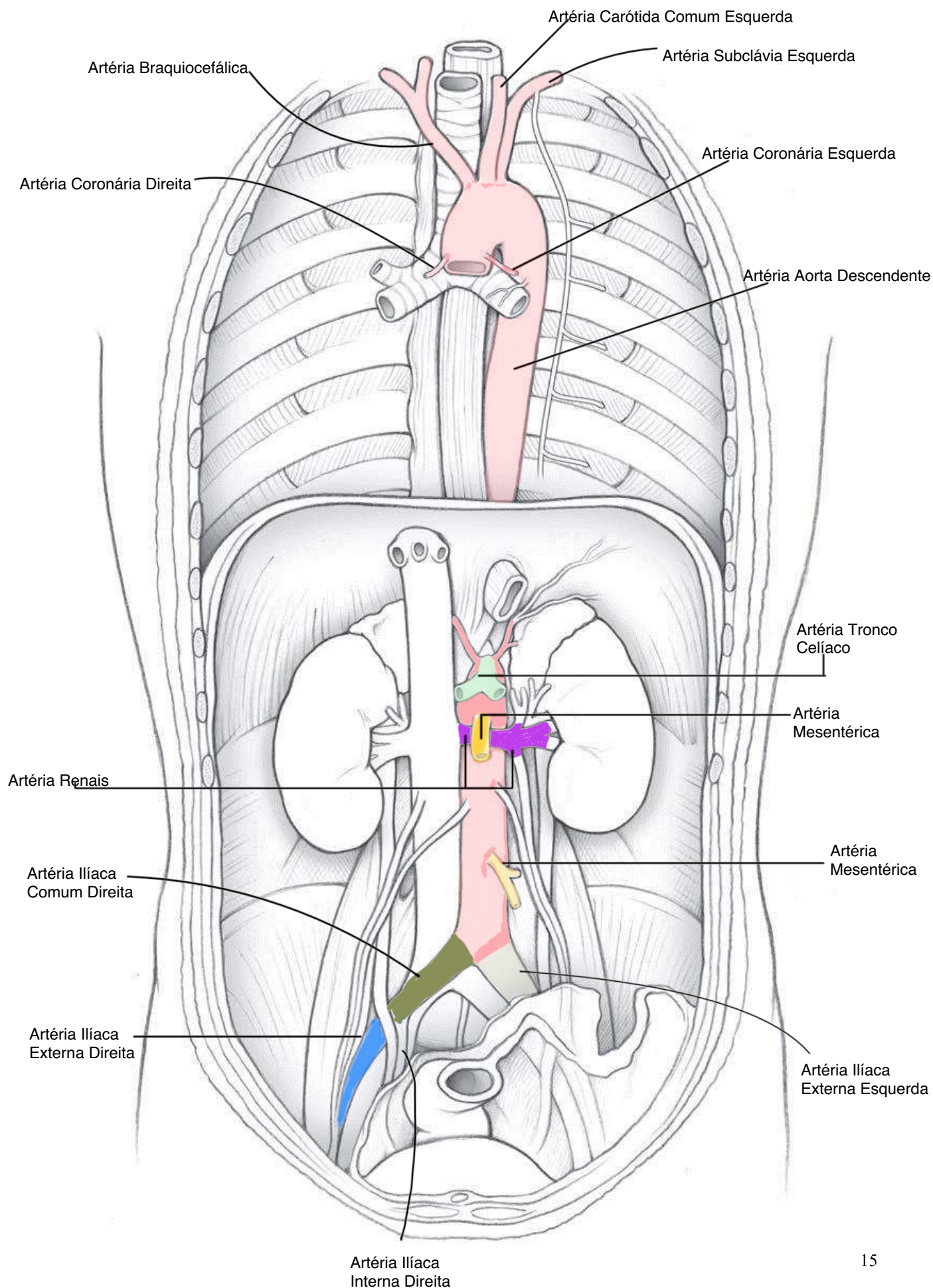

Tórax



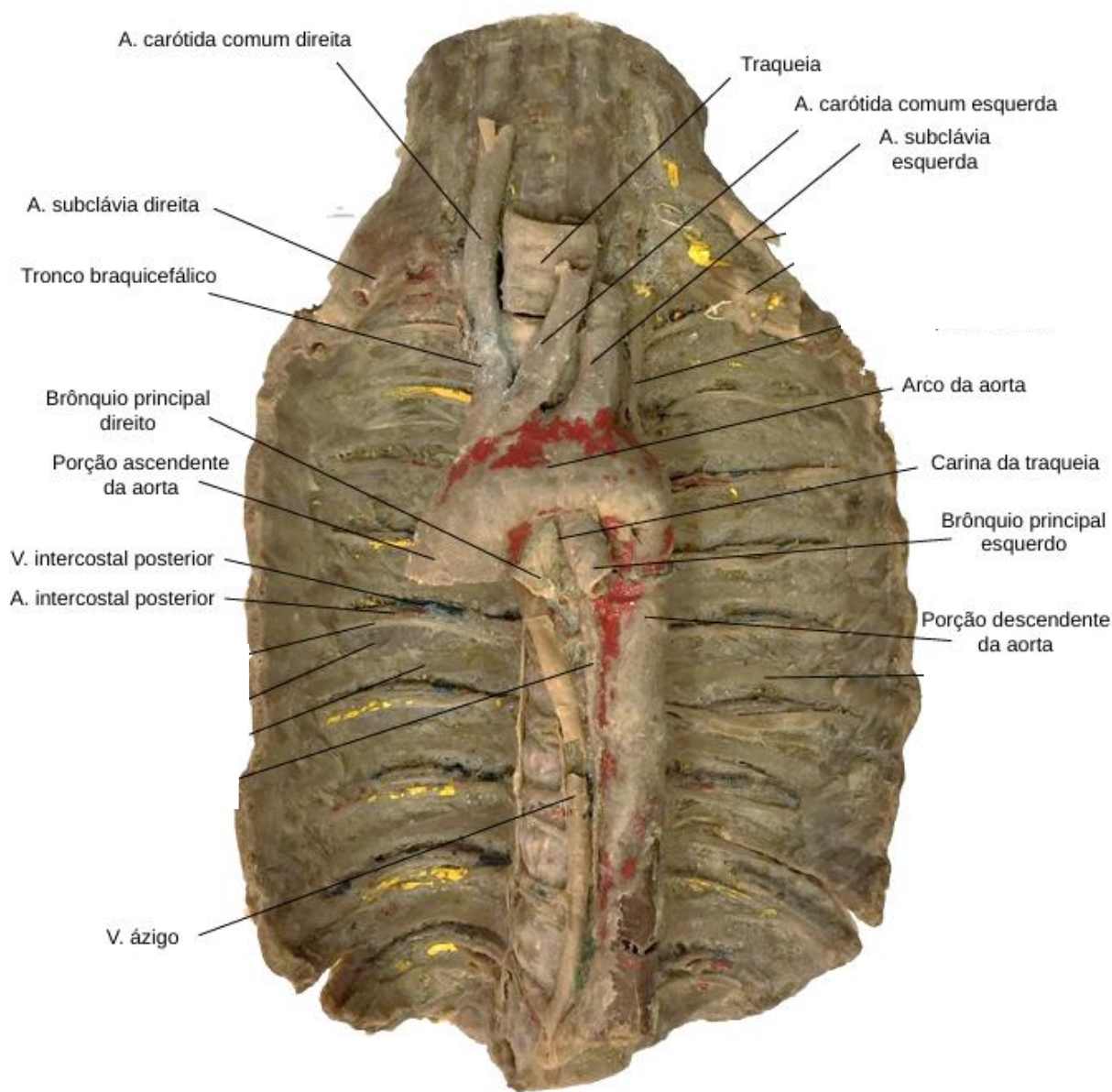

Parede posterior do tórax; vista anterior

Membros Inferiores



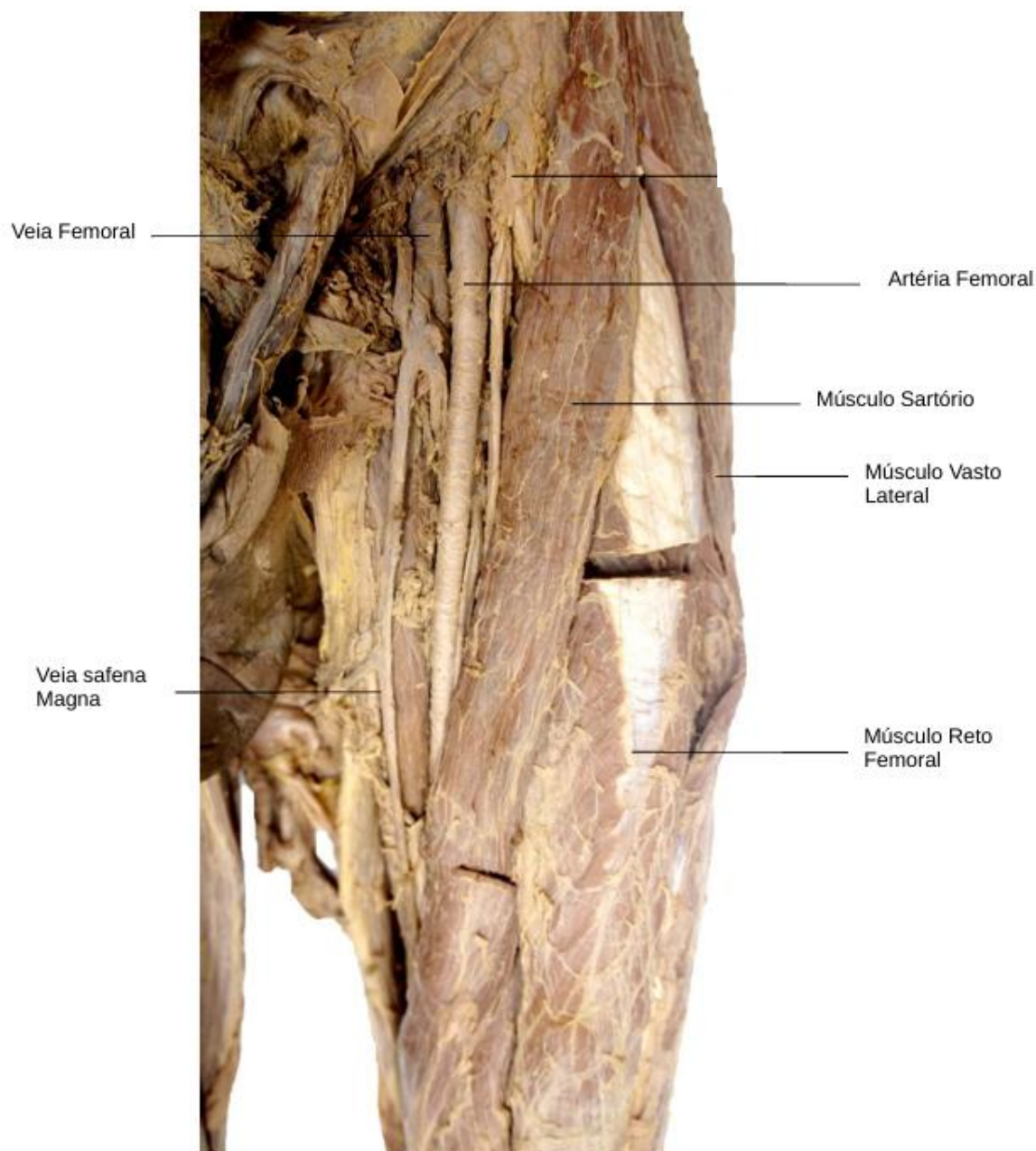

Membro inferior; vista anterior



CENTRO UNIVERSITÁRIO
SÃO CAMILO

ARTÉRIAS

Artéria Ilíaca
Externa Direita

Artéria Ilíaca
Comum Direita

Artéria Ilíaca
Interna Direita

Artéria Femoral

Artéria Poplítea

Artéria Tibial
Anterior

Artéria Dorsal
do pé

Artéria Fibular

Artéria Tibial
Posterior

VEIAS

Veia Ilíaca
Externa Direita

Veia Ilíaca
Comum Direita

Veia Ilíaca
Interna Direita

Veia Femoral

Veia Safena
Magna

Veia Poplítea

Veia Safena

Veia Tibial

Veia Fibular

Veia Tibial





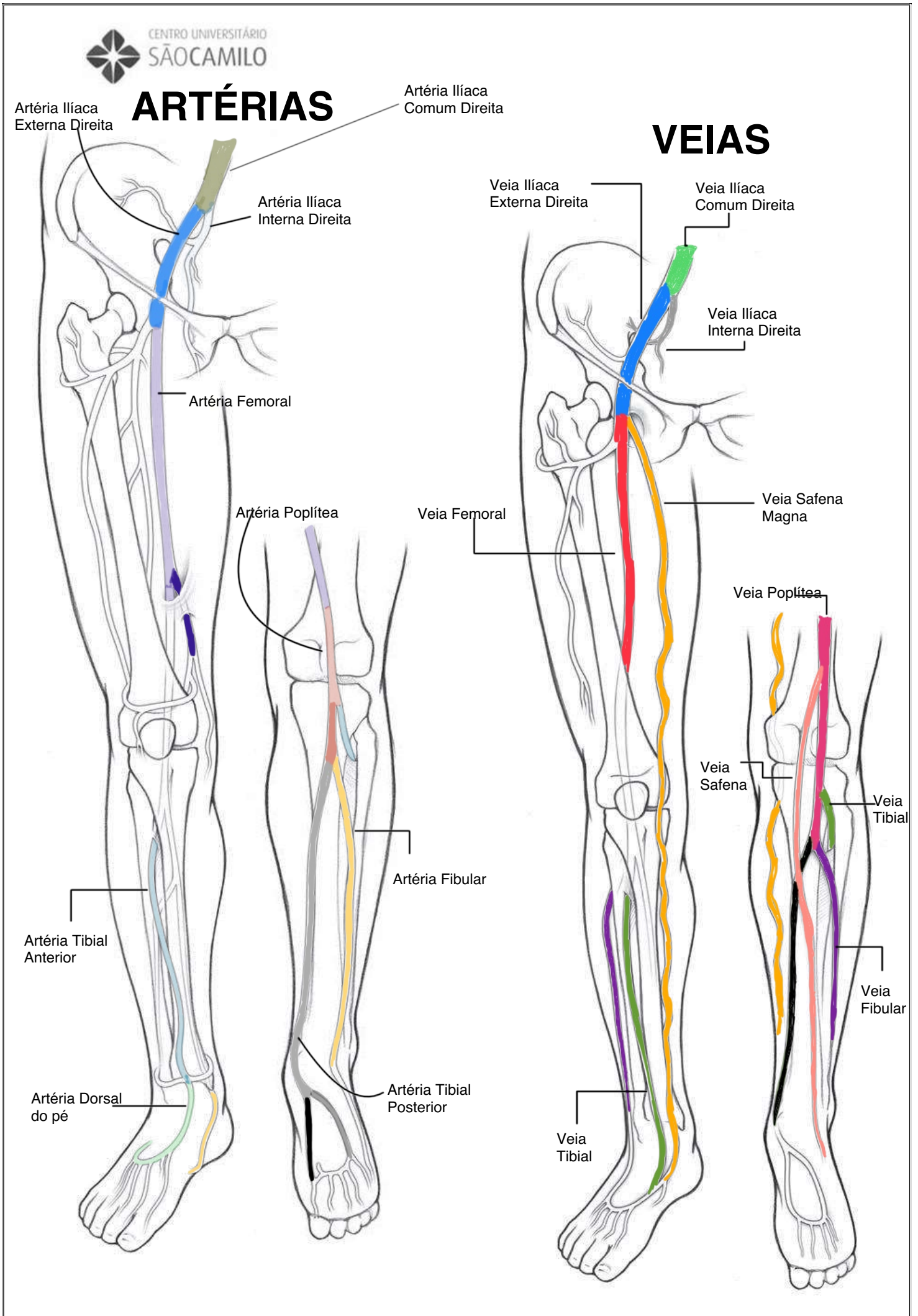

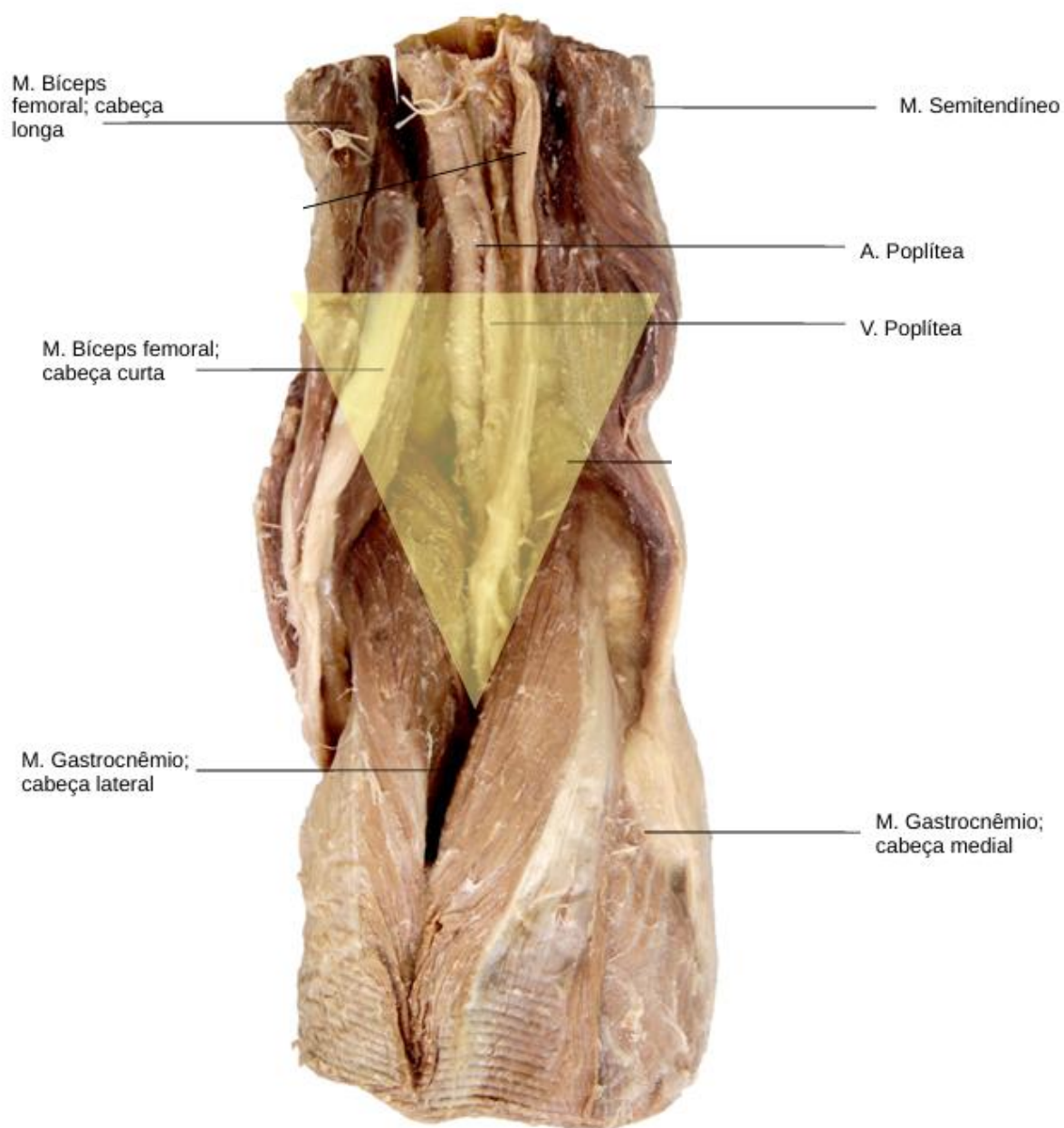

Fossa poplítea; vista posterior