Cavidade oral



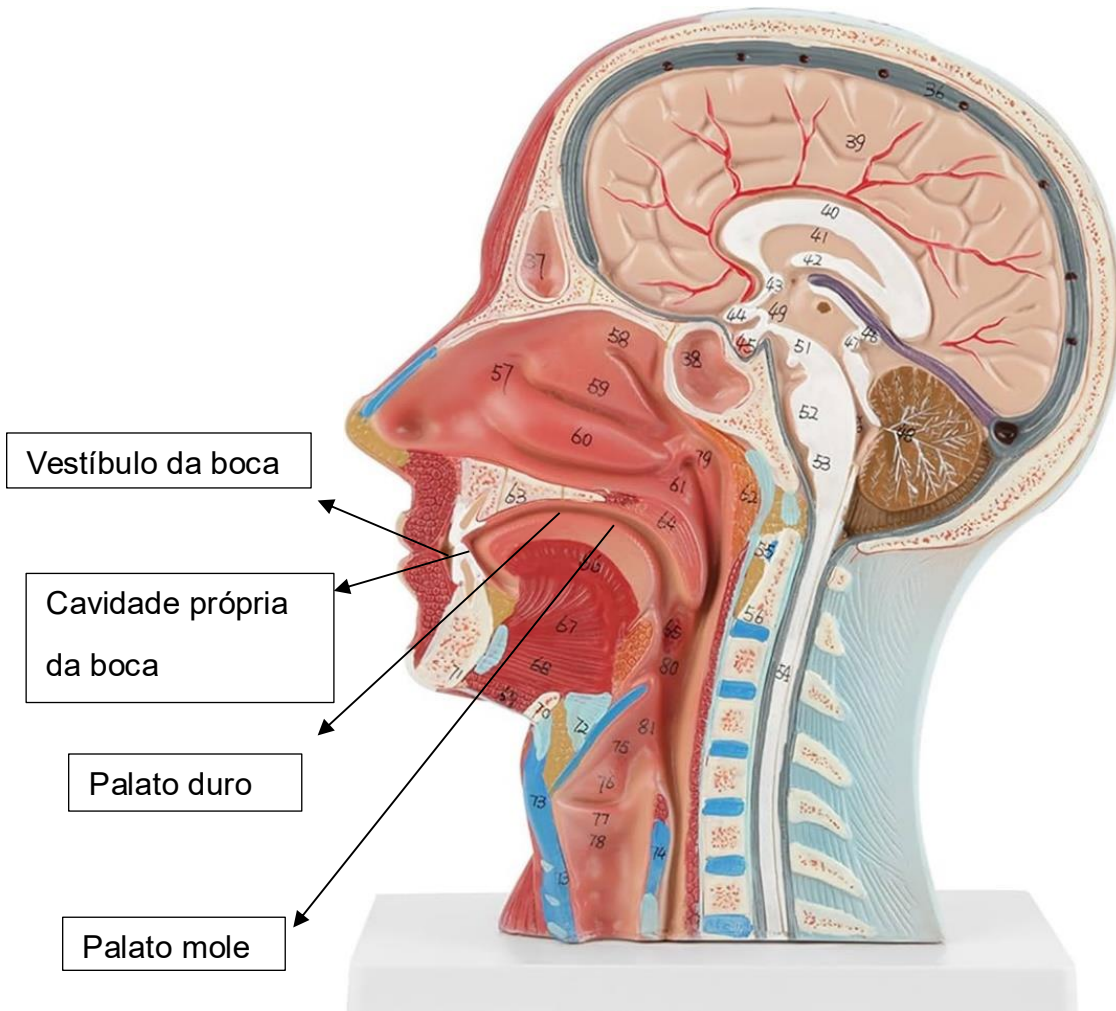

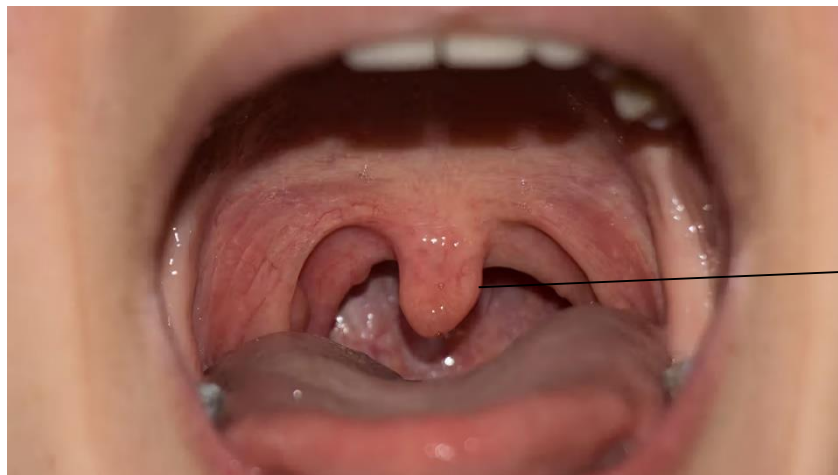

Úvula palatina

Língua



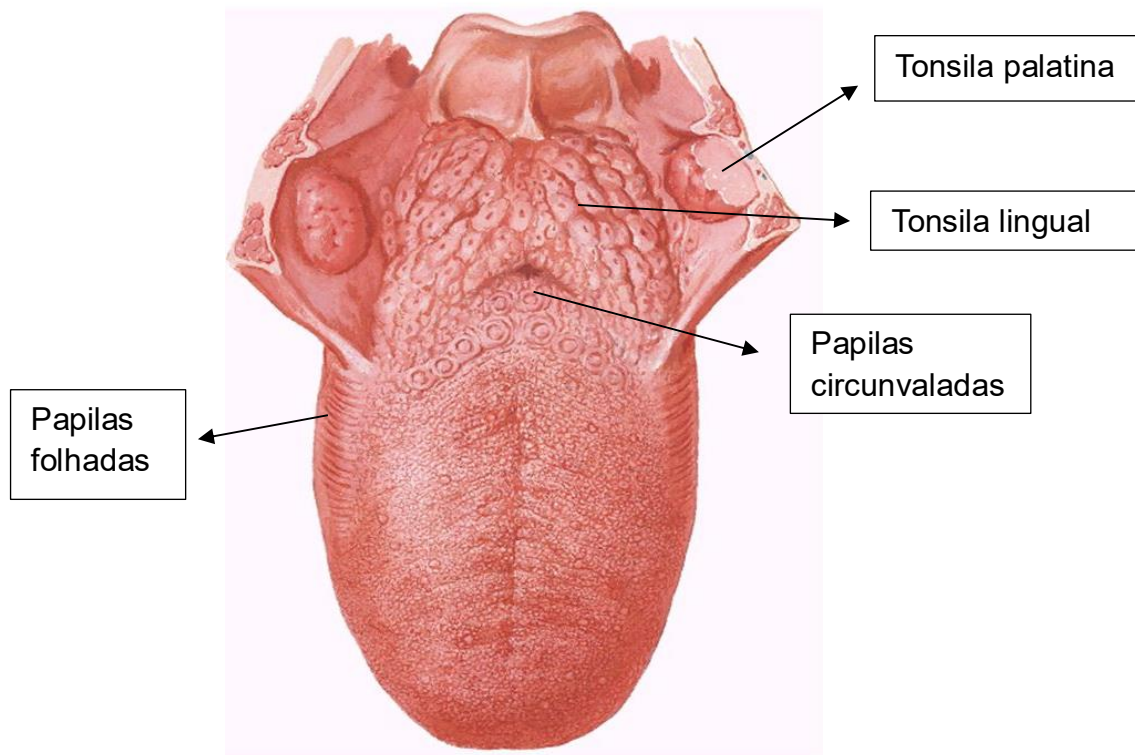

*Músculo intrínseco da língua (longitudinal superior)

*Músculo extrínseco da língua (genioglosso)

Dentes



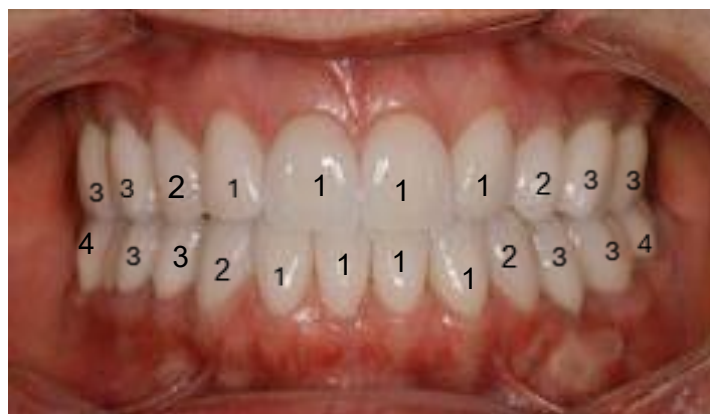

- 1 – Incisivos
- 2 – Caninos
- 3 – Pré-molar
- 4 – Molar

Parte oral da faringe

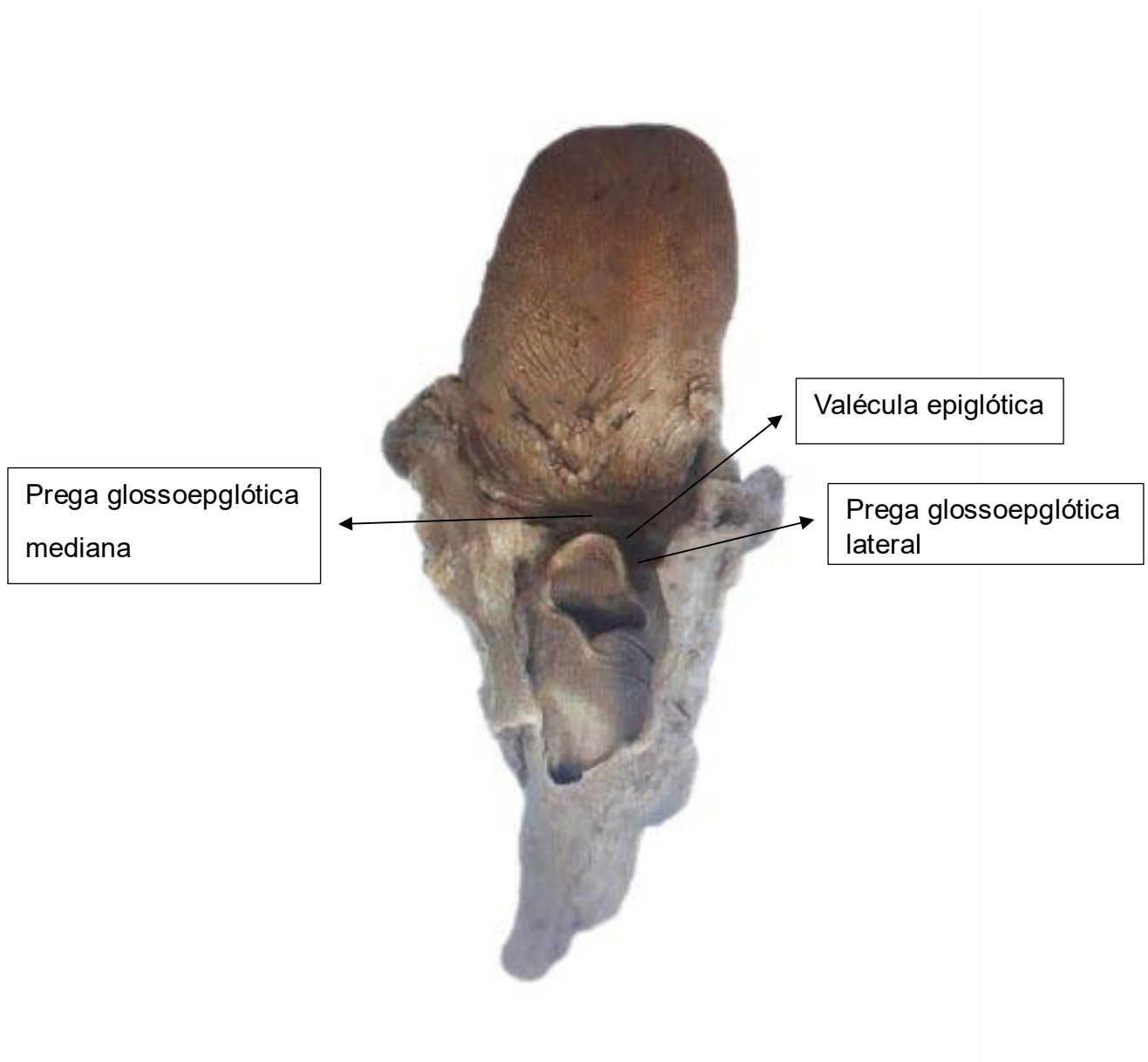

*Faringe - vista posterior

Esôfago



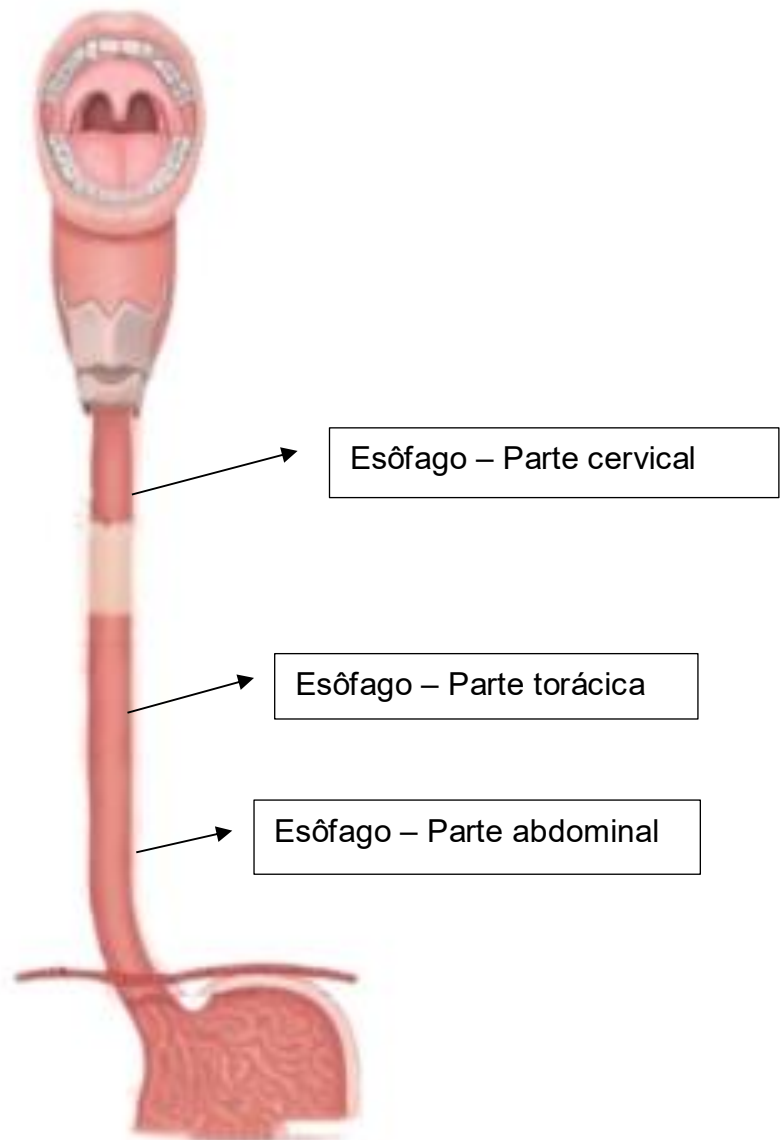

*Esôfago – vista anterior

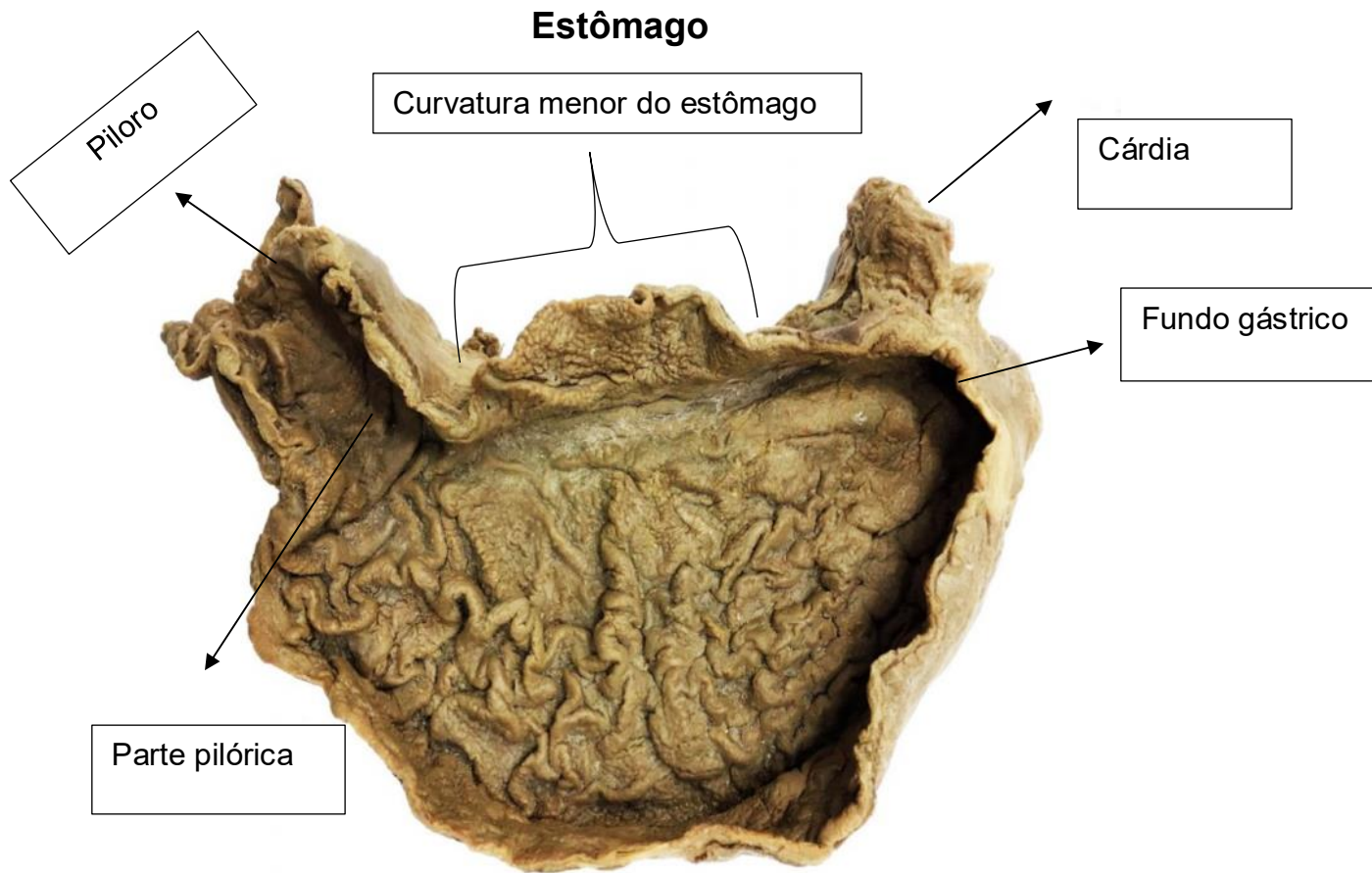

*Estômago – vista anterior



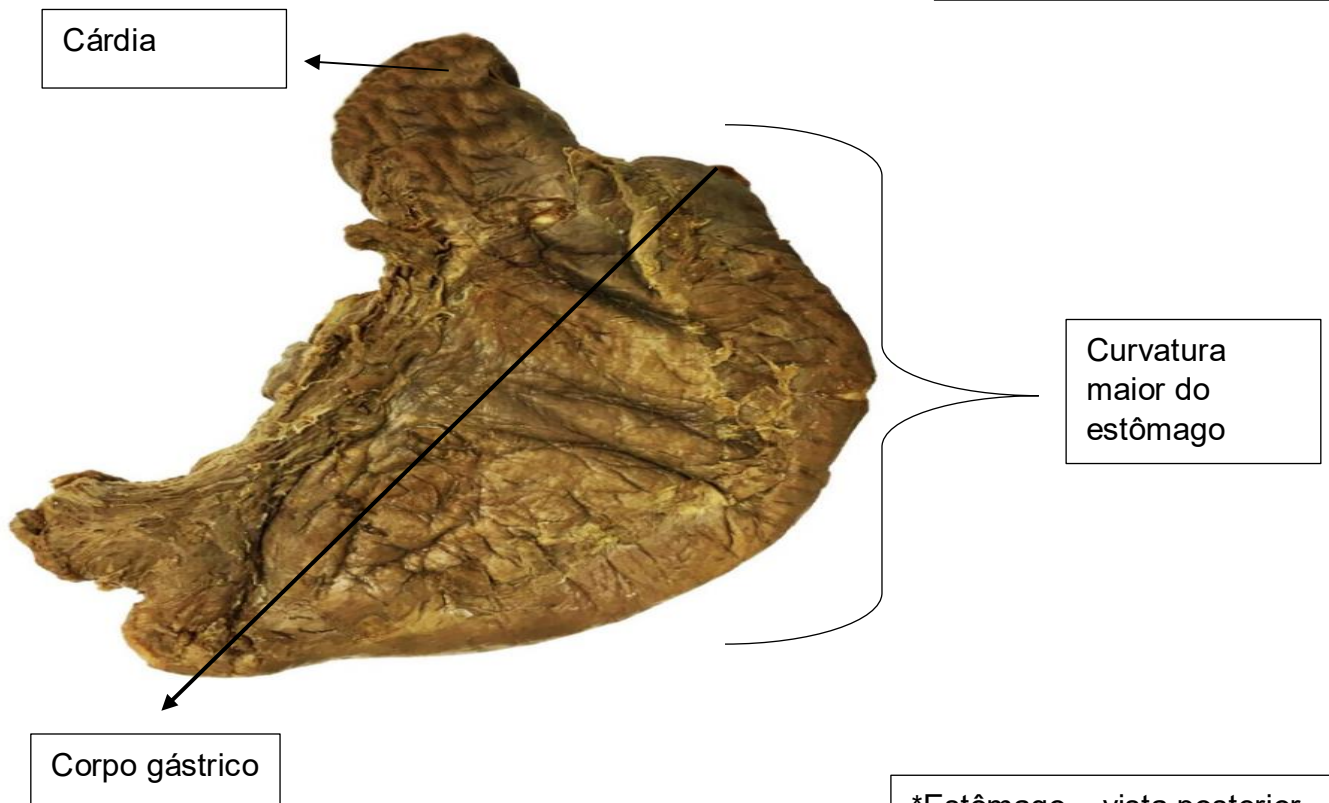

*Estômago – vista posterior

Intestino delgado



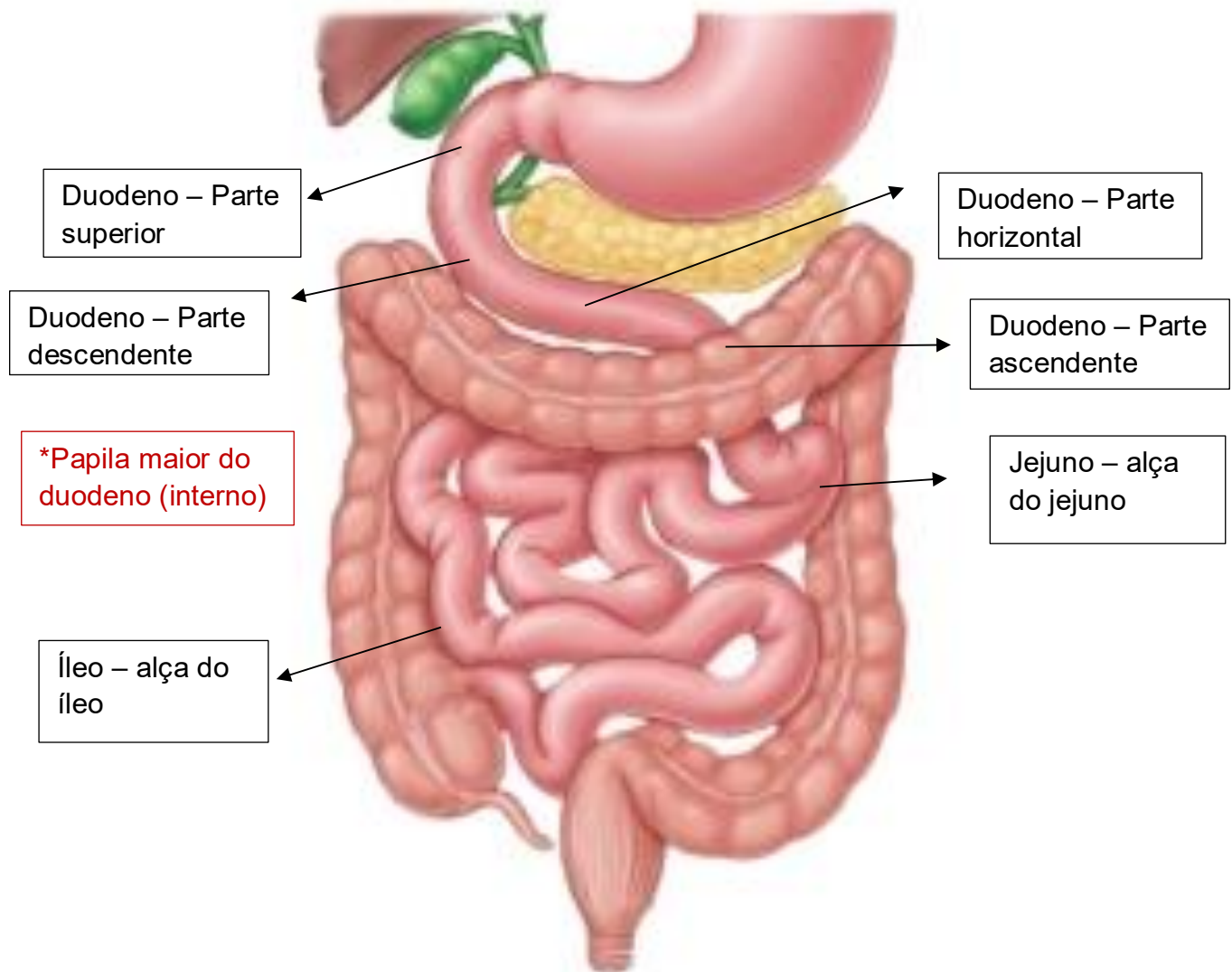

*Intestino delgado – vista anterior