Sistema Esquelético

Crânio



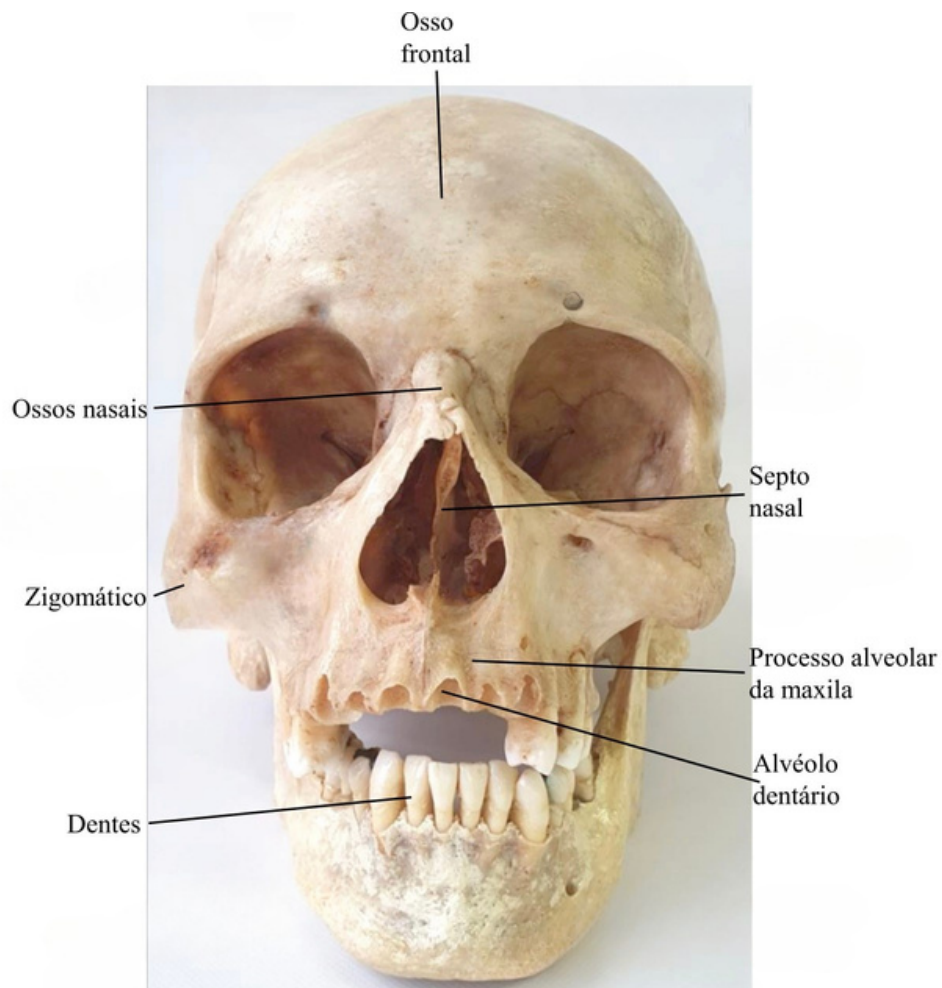

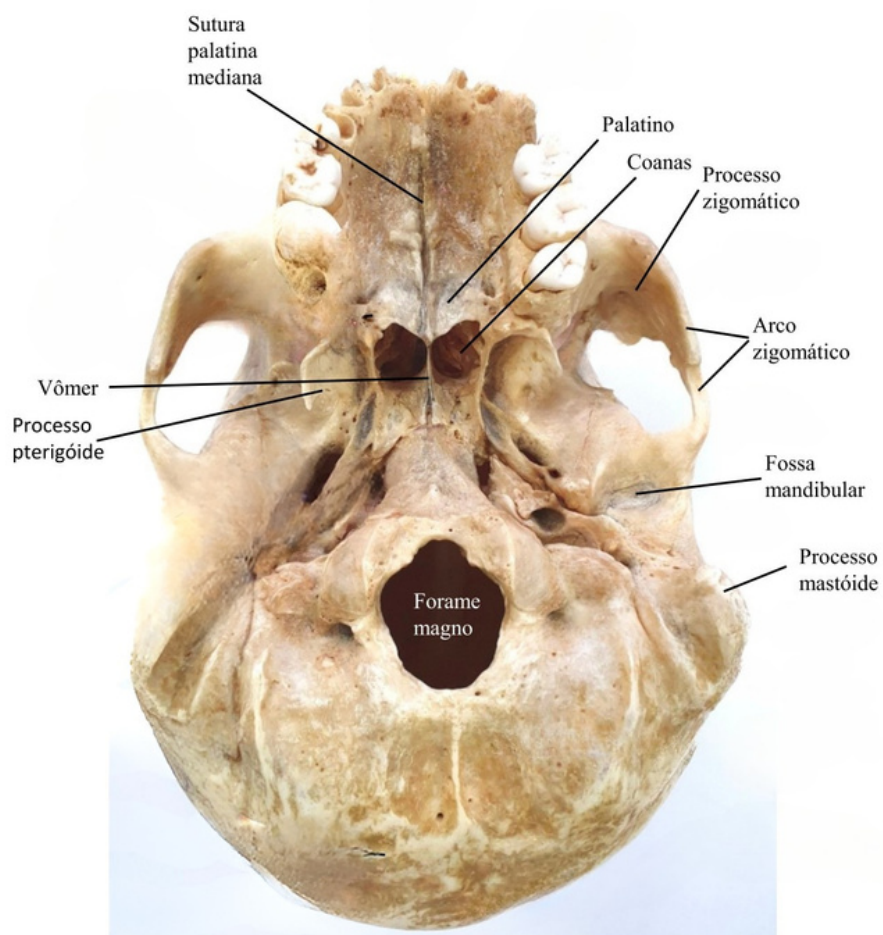

Sistema Esquelético



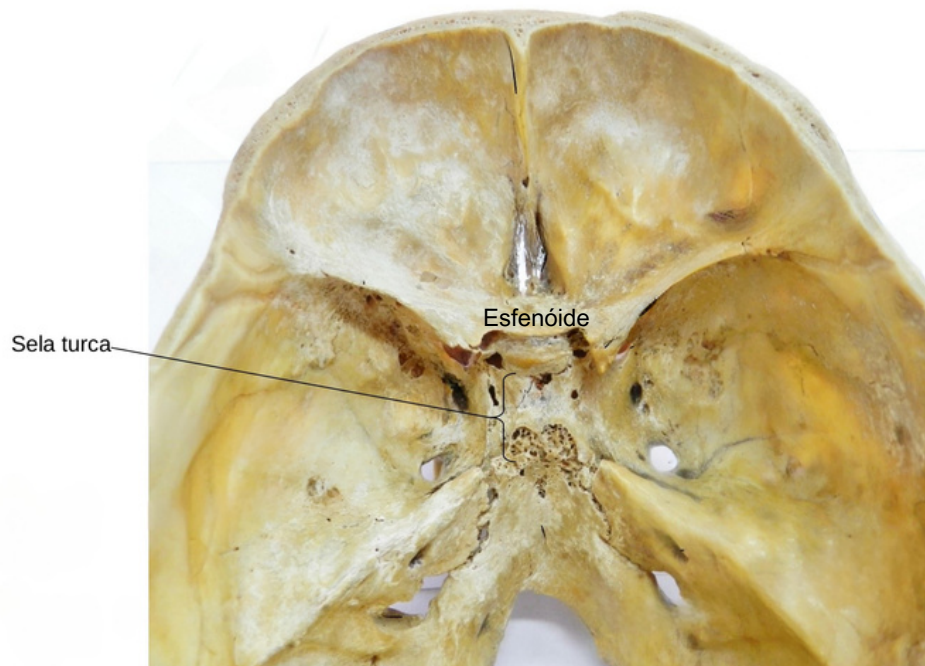

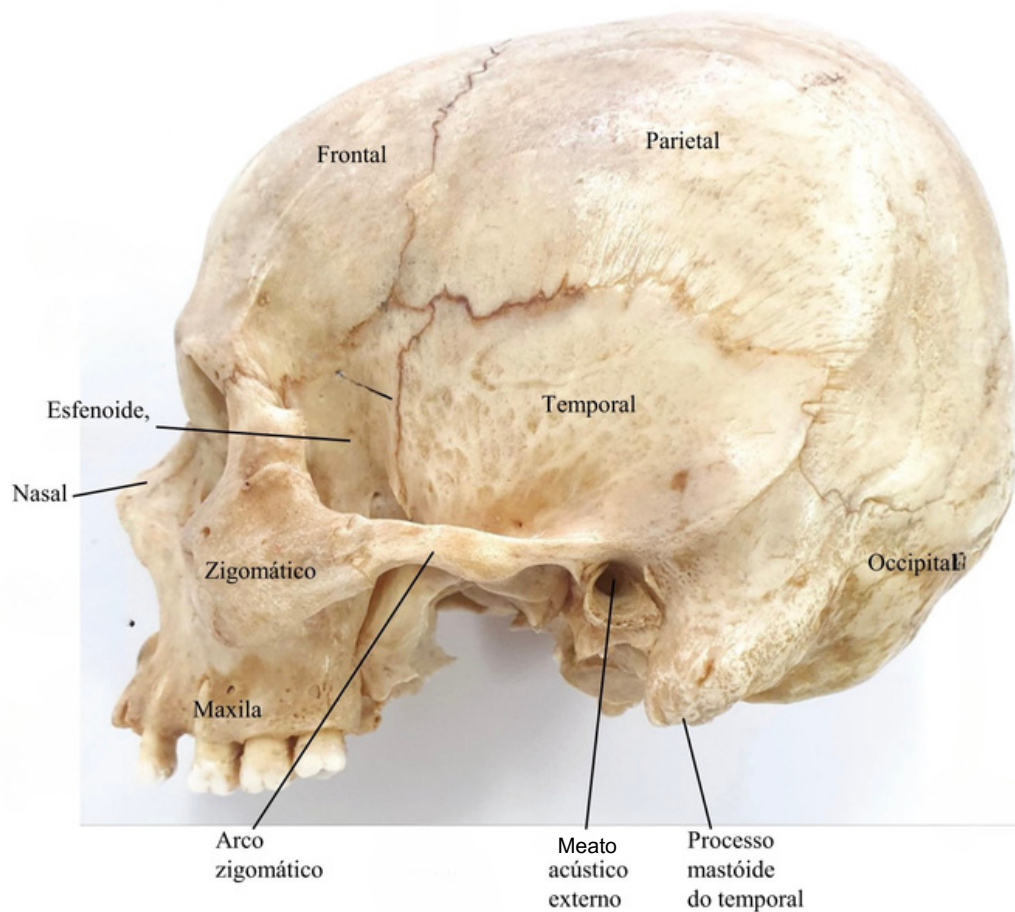

Sistema Esquelético



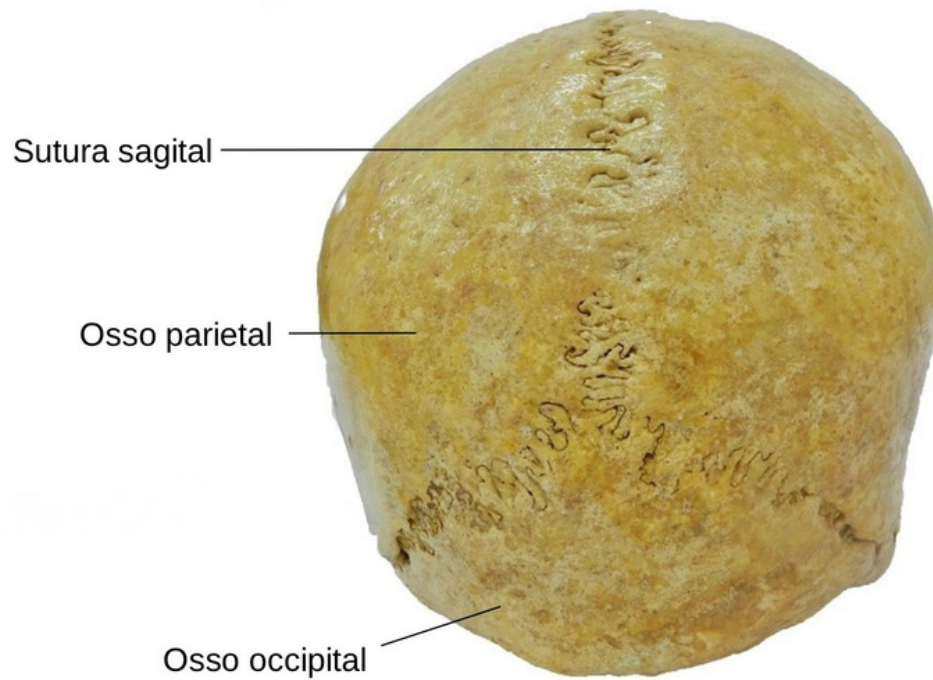

Mandíbula



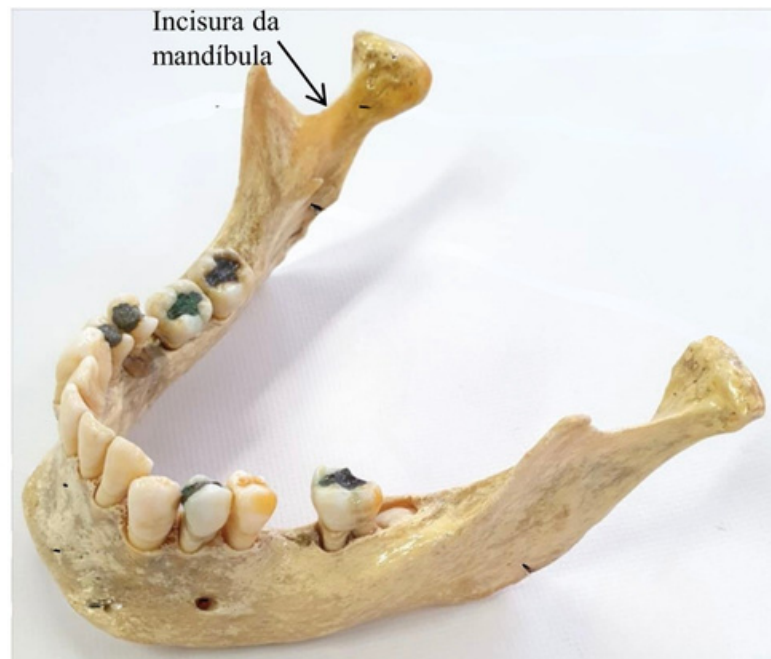

Sistema Esquelético

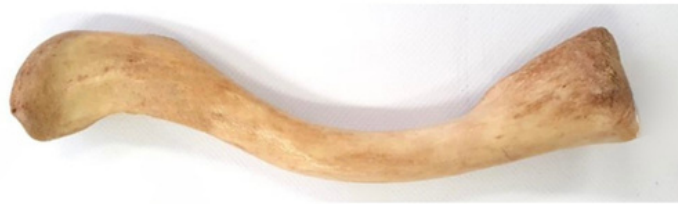

A



B

Clavícula. A. Vista superior. B. Vista inferior.



Osso esterno. Vista anterior

Sistema Esquelético

Escápula



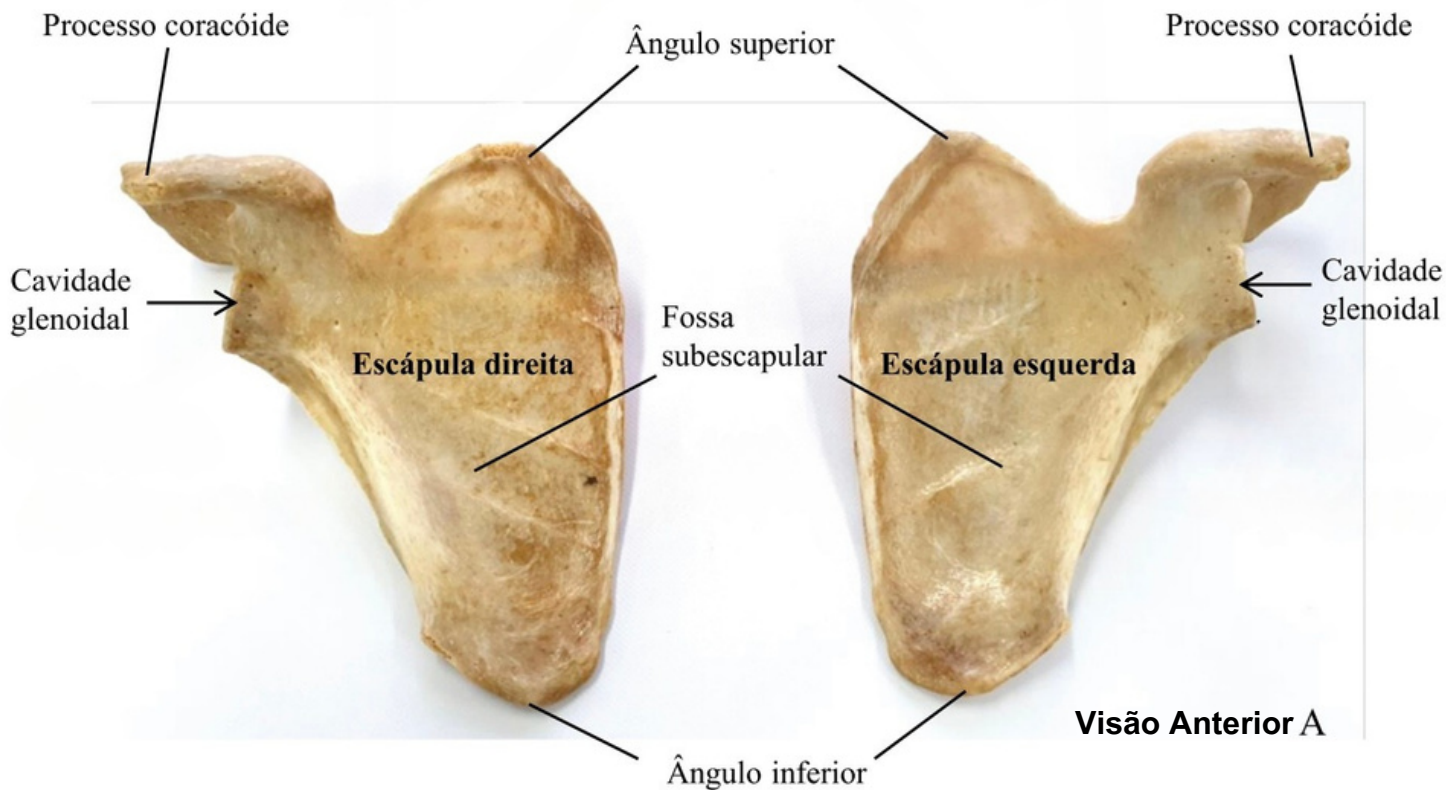

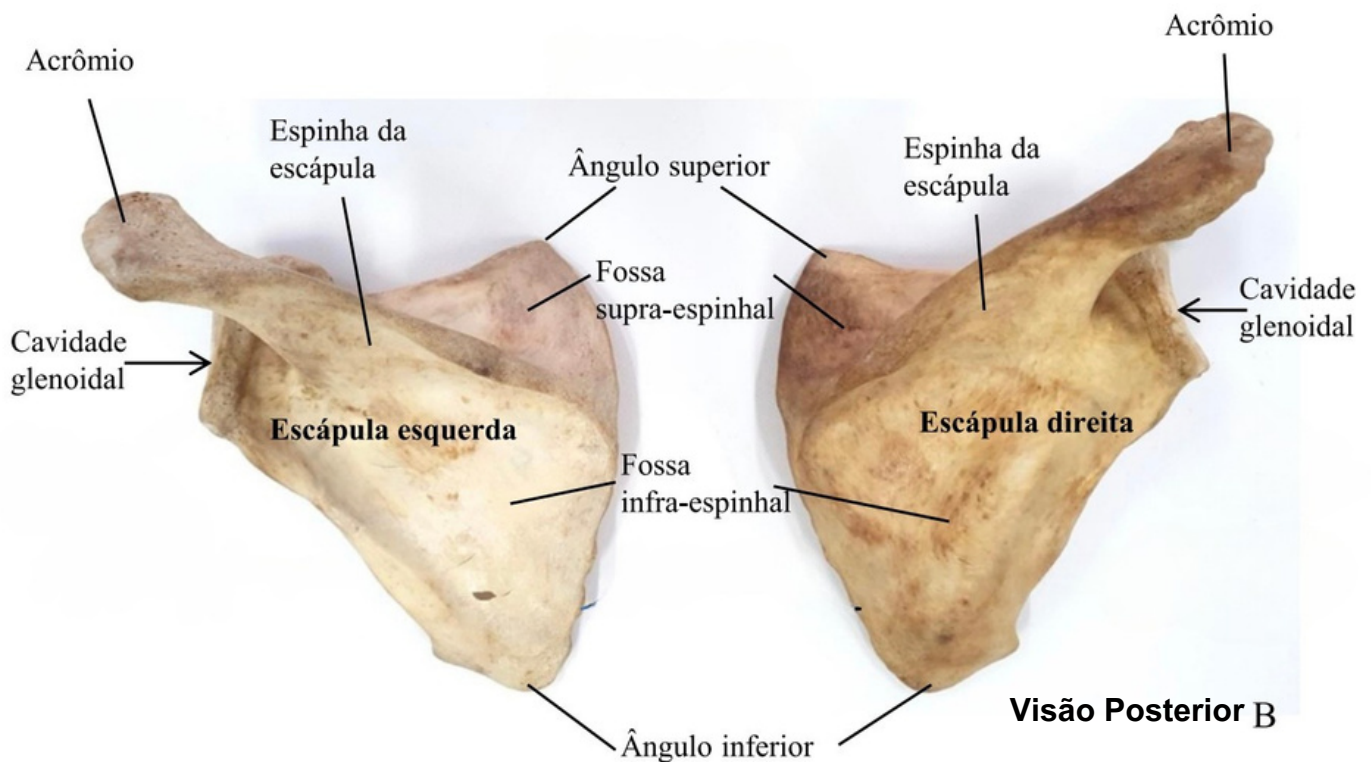

Sistema Esquelético

Úmero



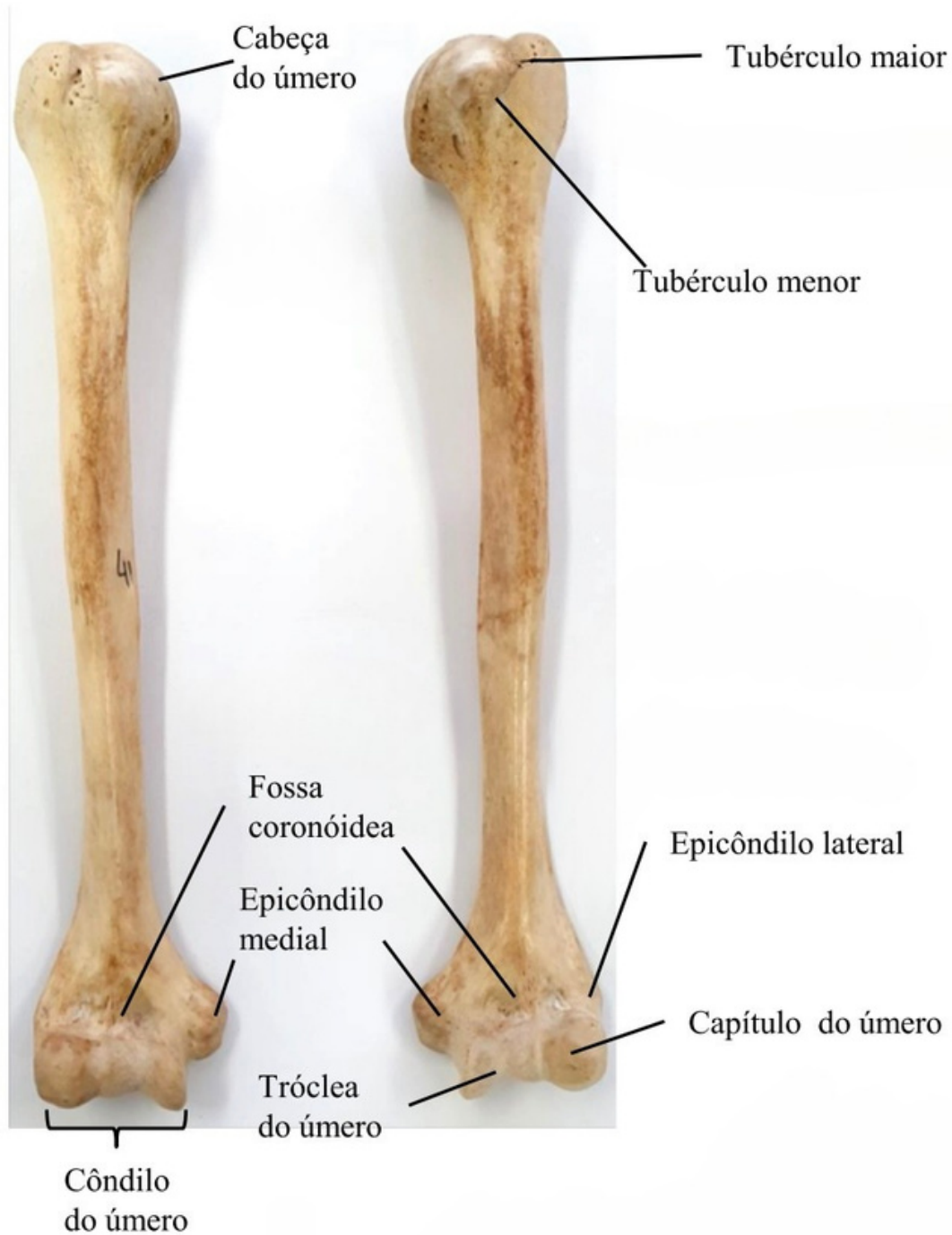

Sistema Esquelético

Rádio e Ulna



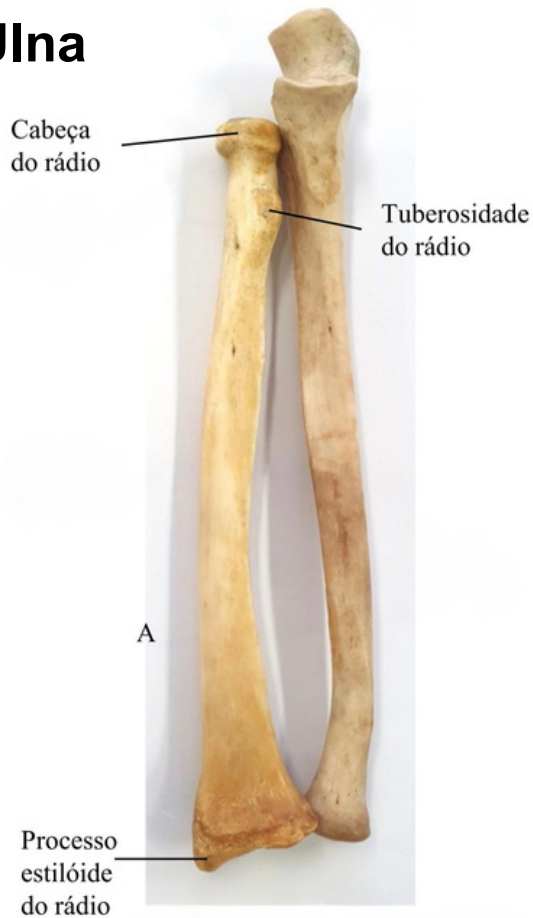

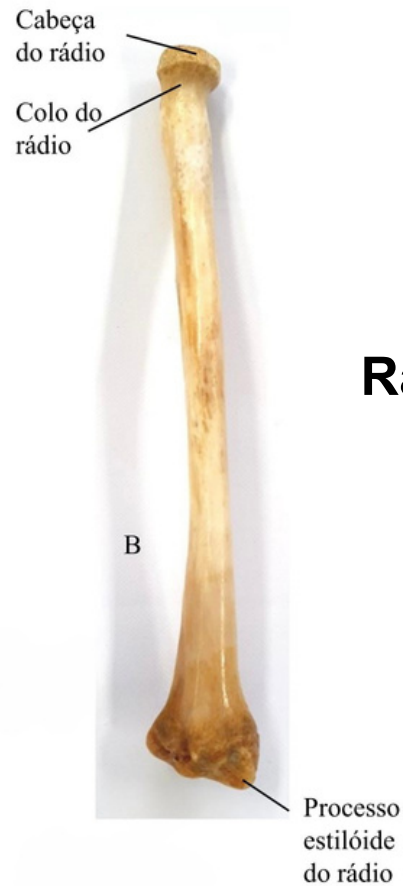

Rádio



Ulna

Sistema Esquelético

Mão



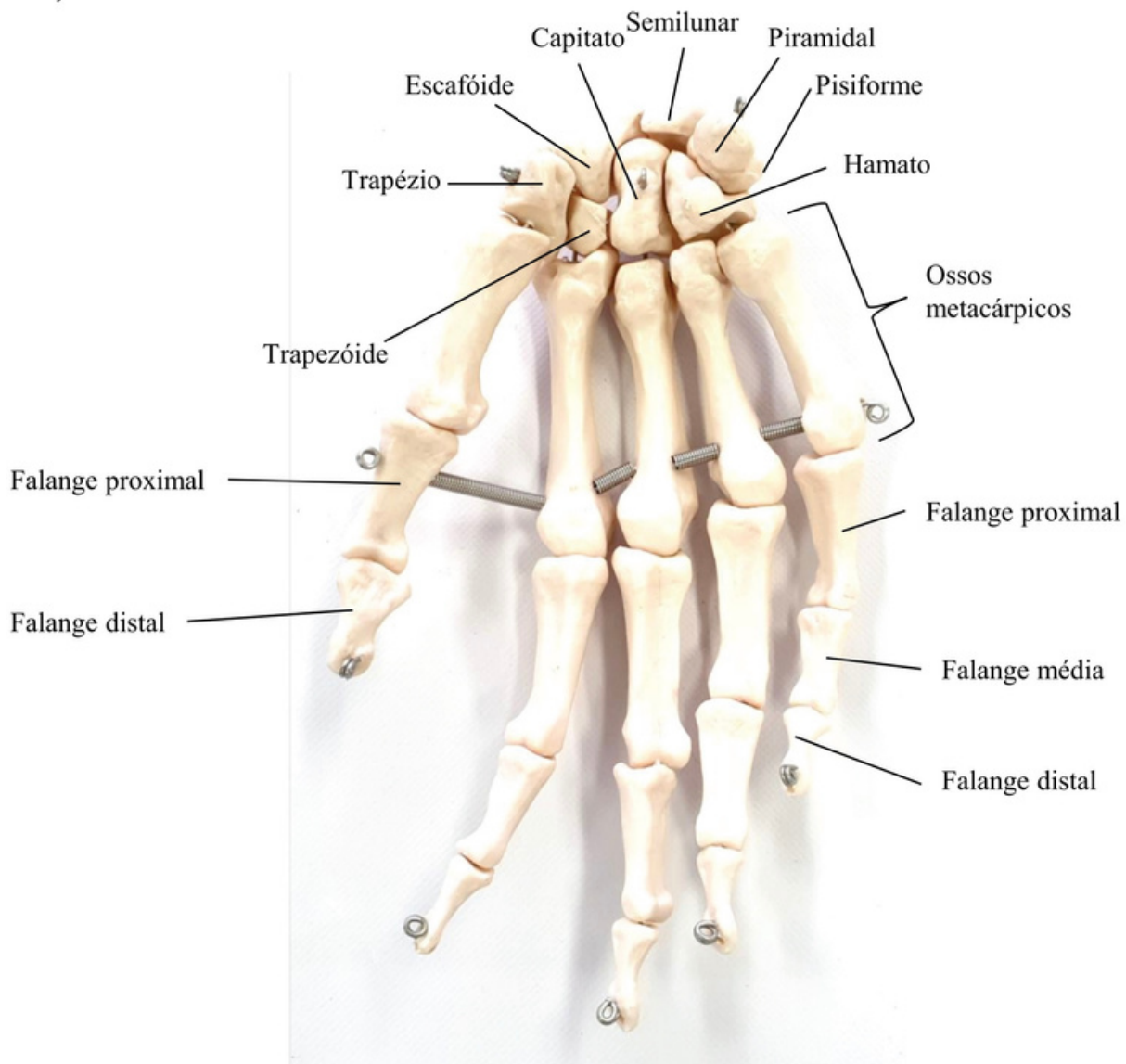

Sistema Esquelético

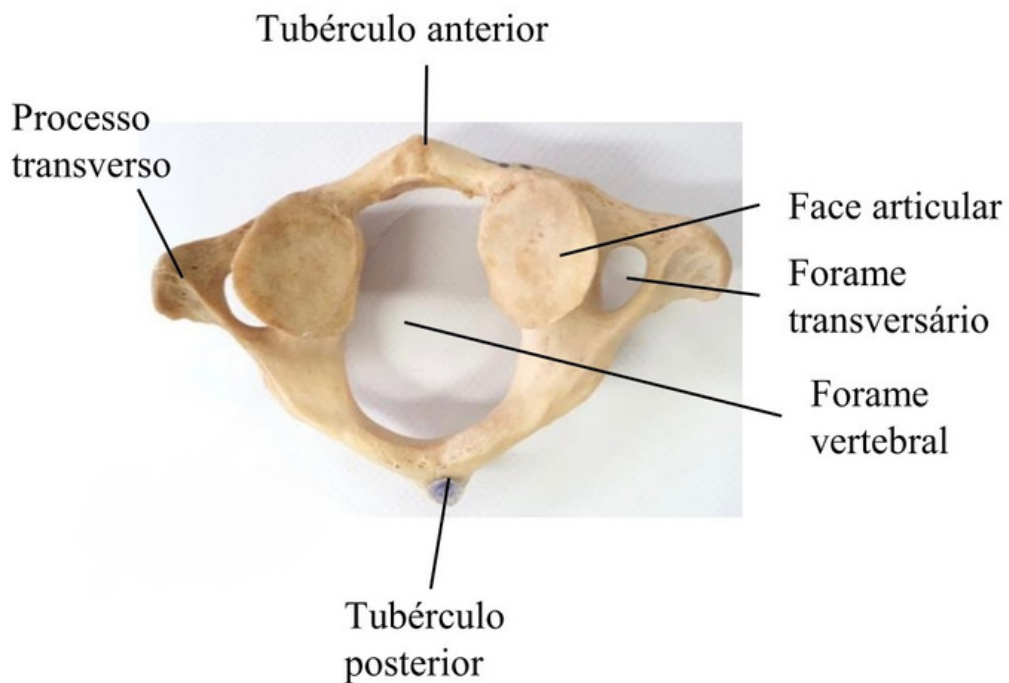

Vértebra cervical - C1 ou Atlas.



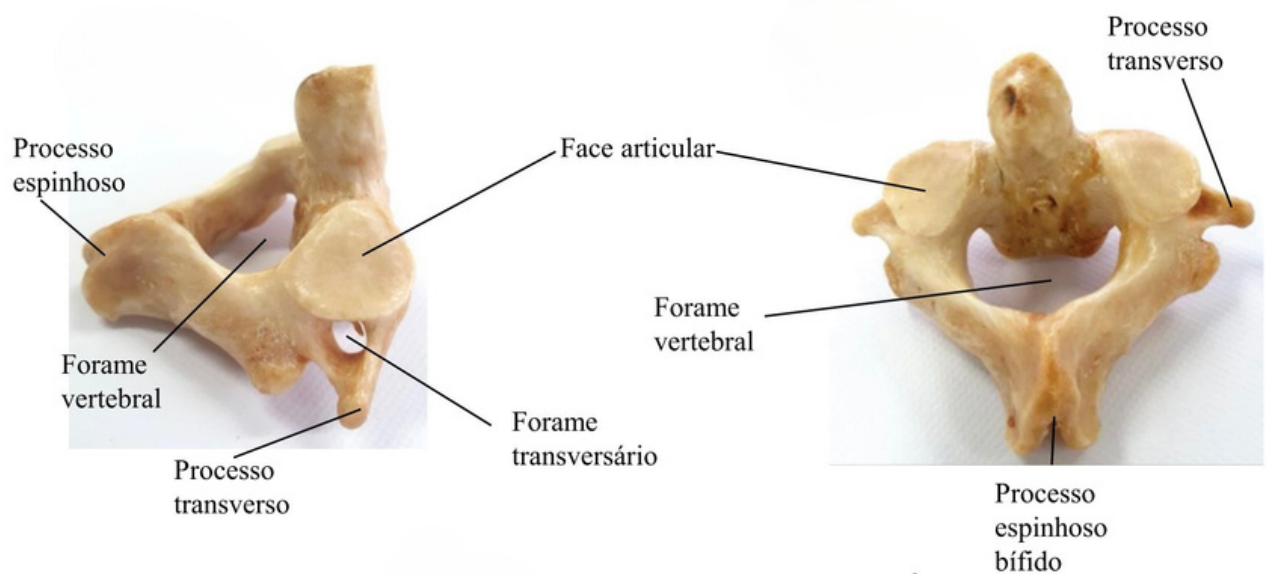

Vértebra cervical - C2 ou Áxis.

Sistema Esquelético



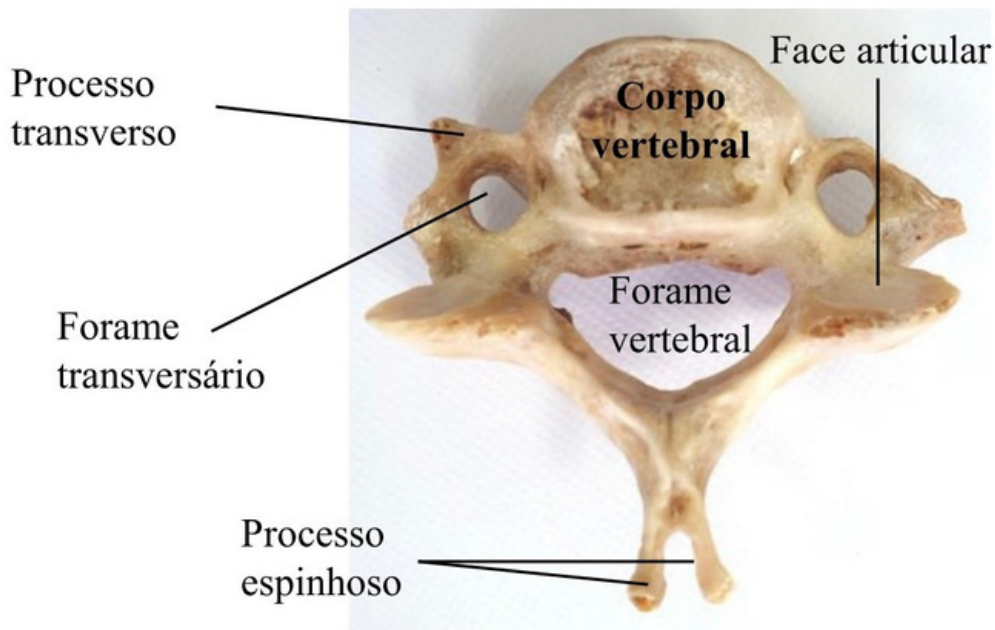

Vértebra cervical de C3 a C6.

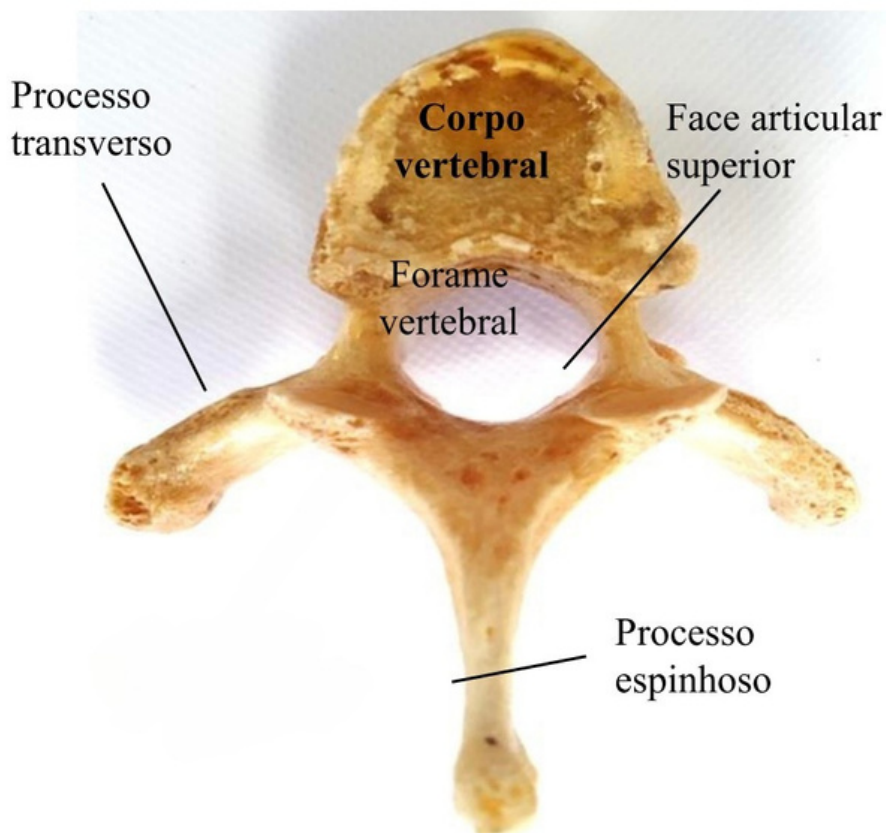

Fig. 3.13: Vértebra torácica típica.

Sistema Esquelético



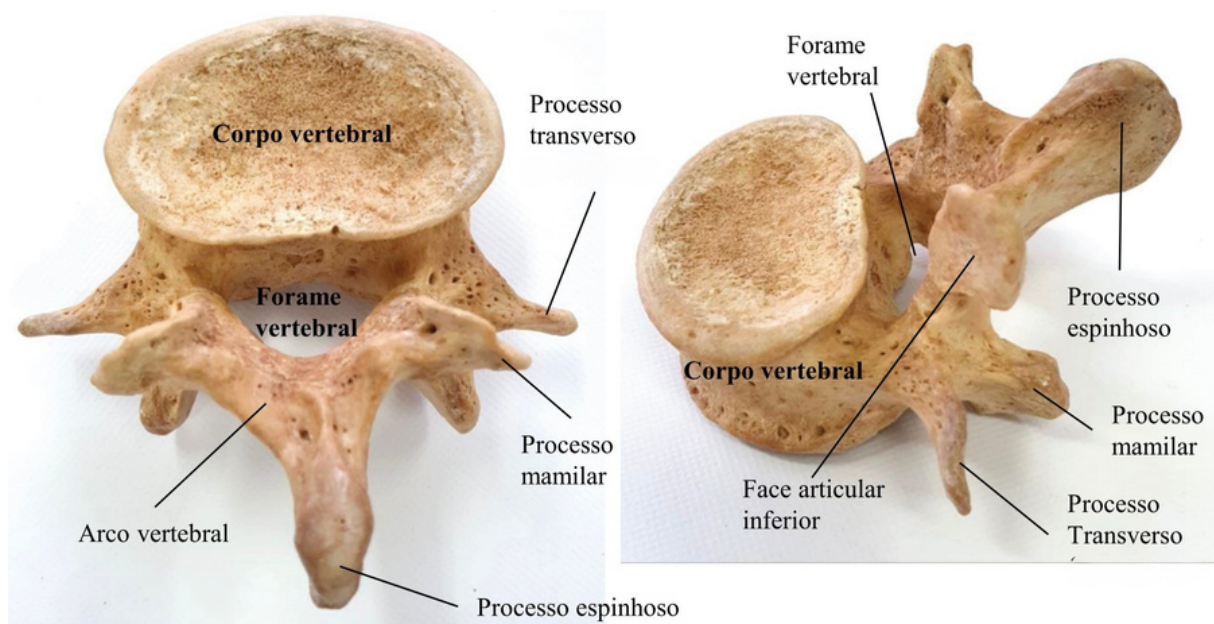

Vértebra lombar.



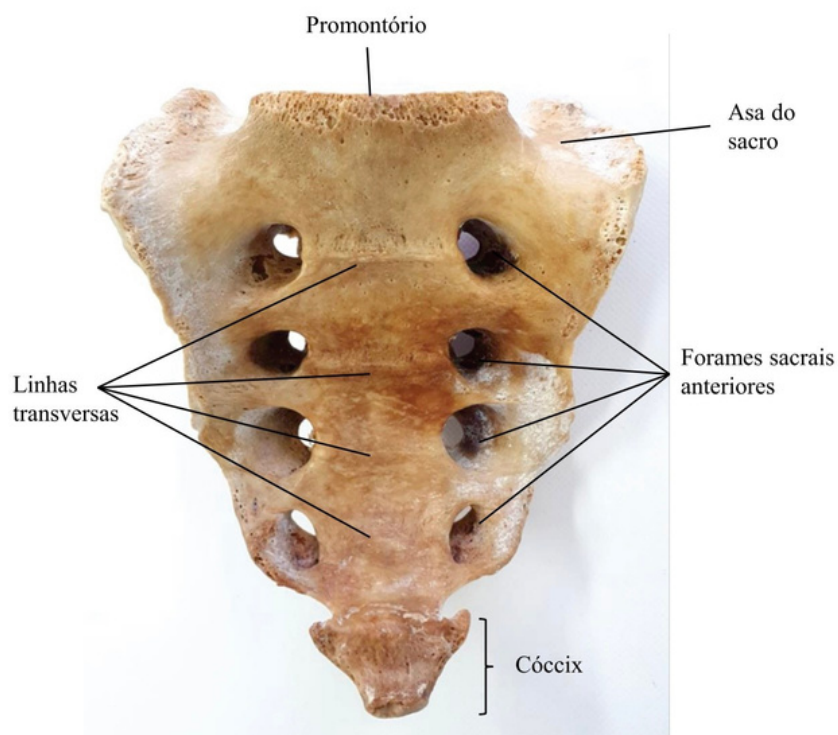

Osso sacro. Vista anterior.

Sistema Esquelético

Vértebras
Cervicais I-VII

Vértebras
Torácicas I-XII

Vértebras
Lombares I-V

Sacro



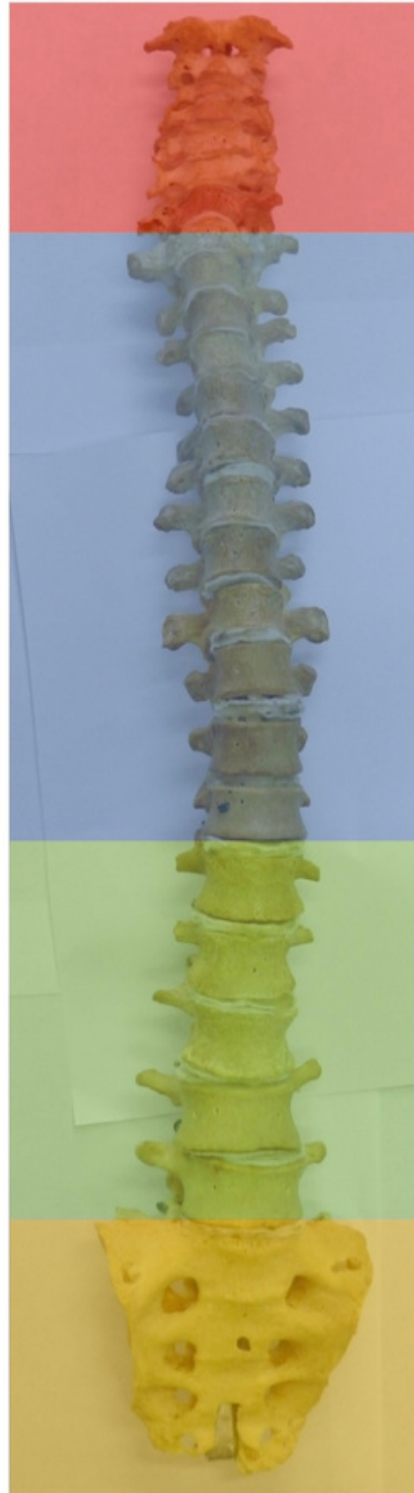

Sistema Esquelético



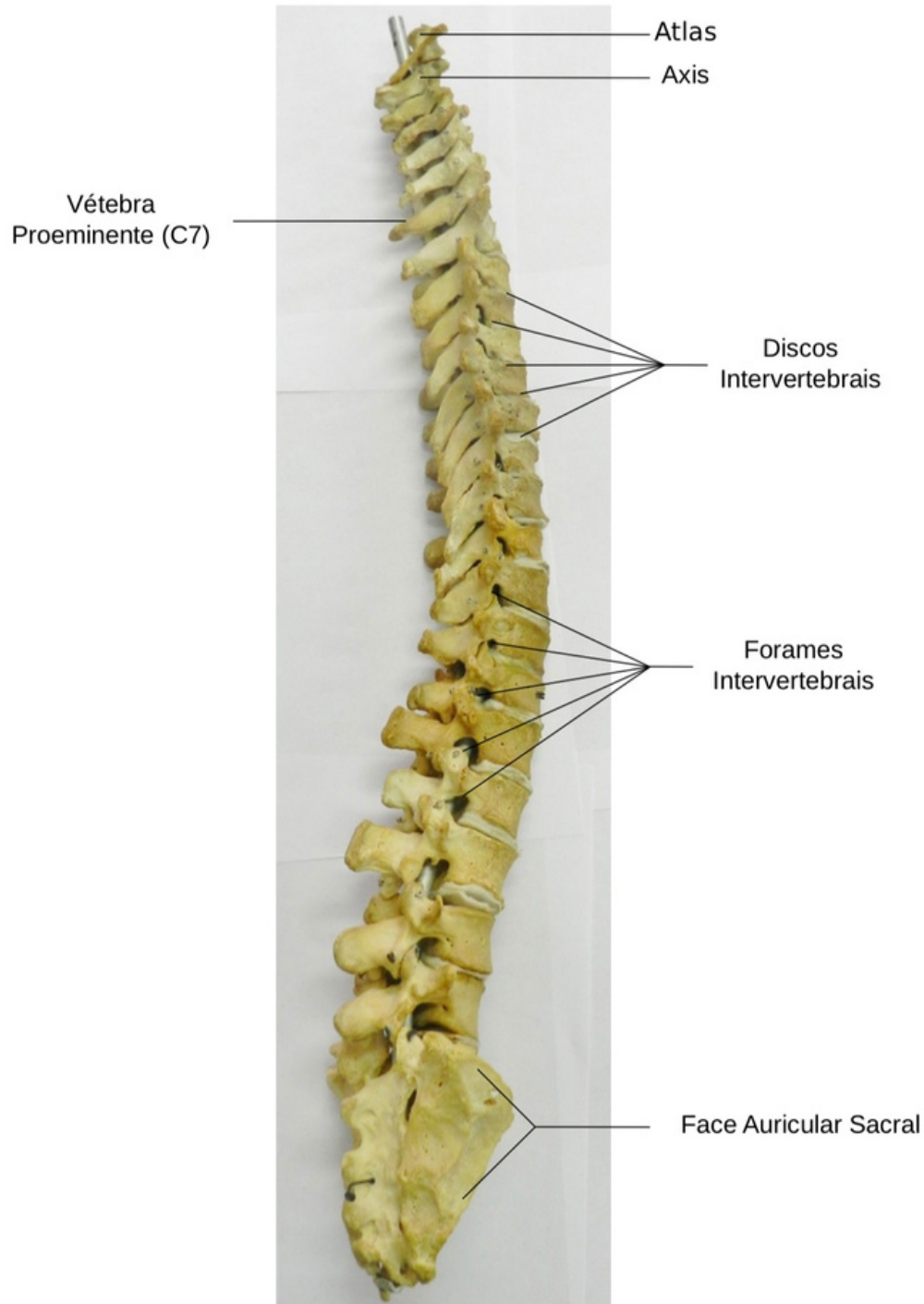

Sistema Esquelético



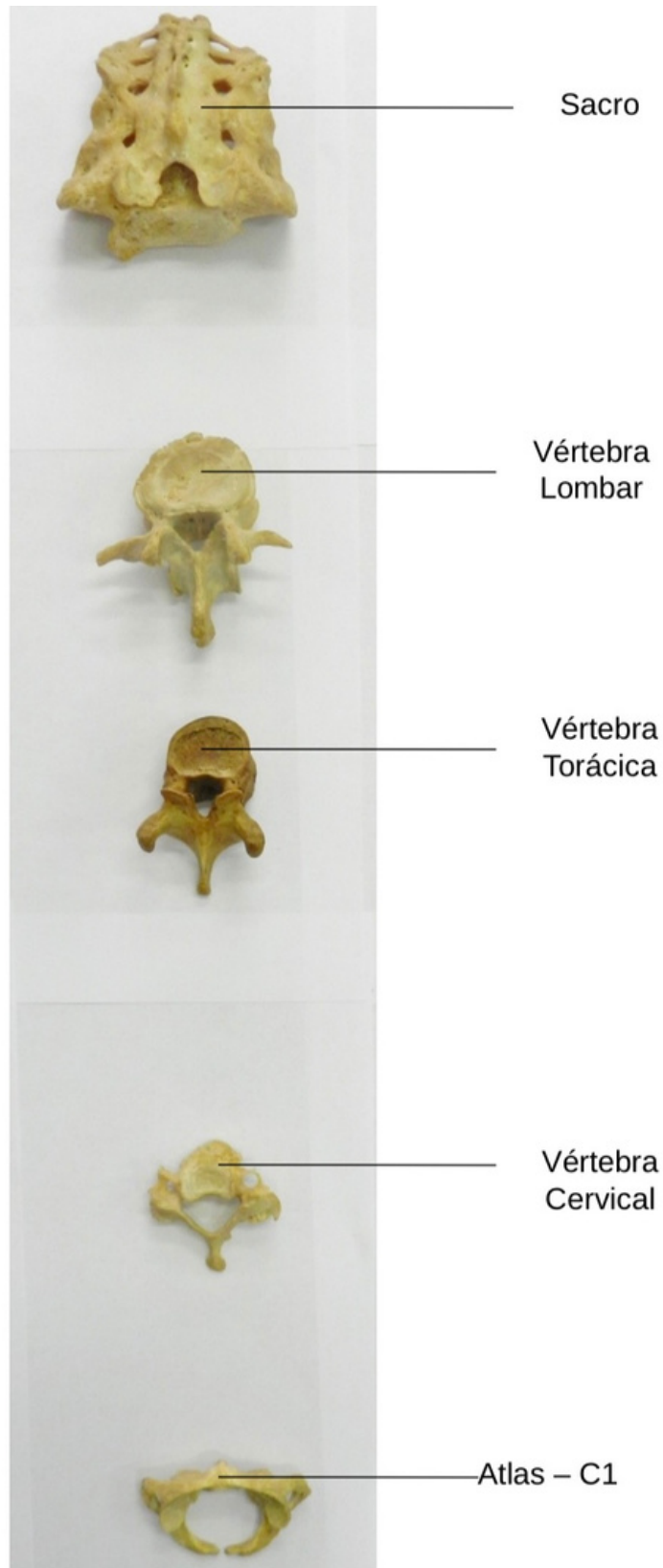

Sistema Esquelético



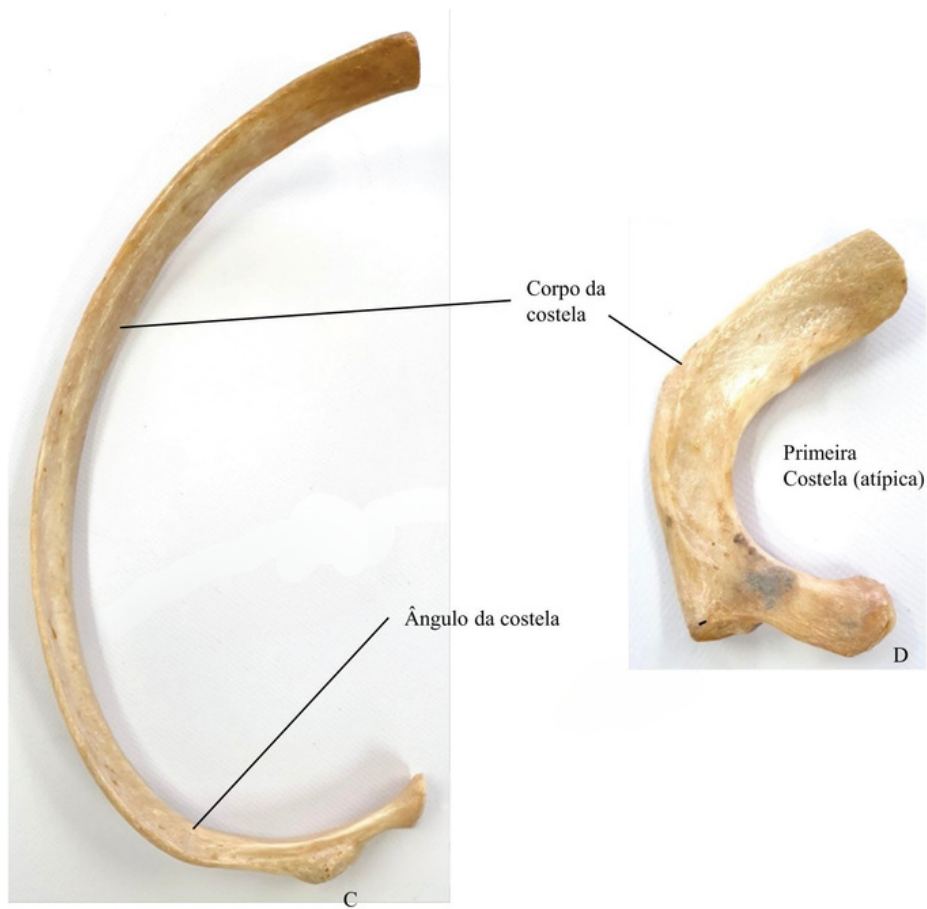

C. Costela típica. D. Primeira

Sistema Esquelético

Osso do Quadril

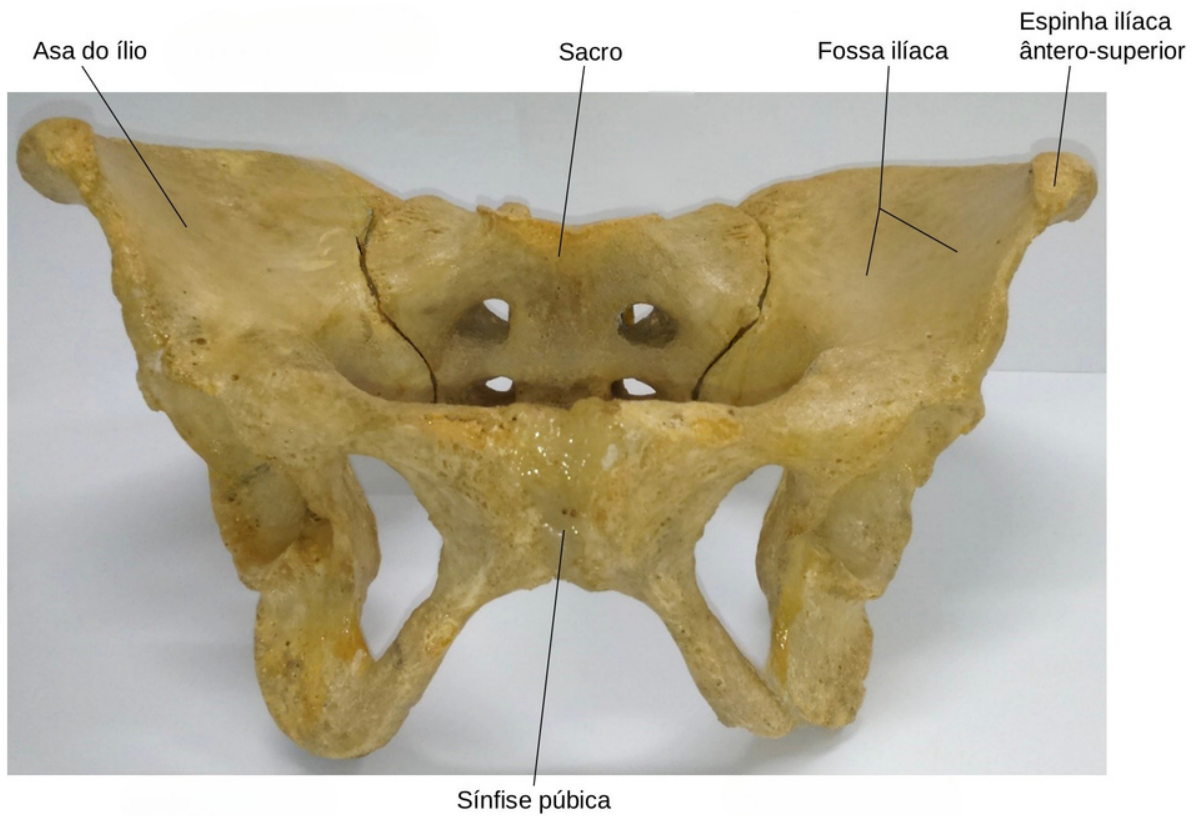

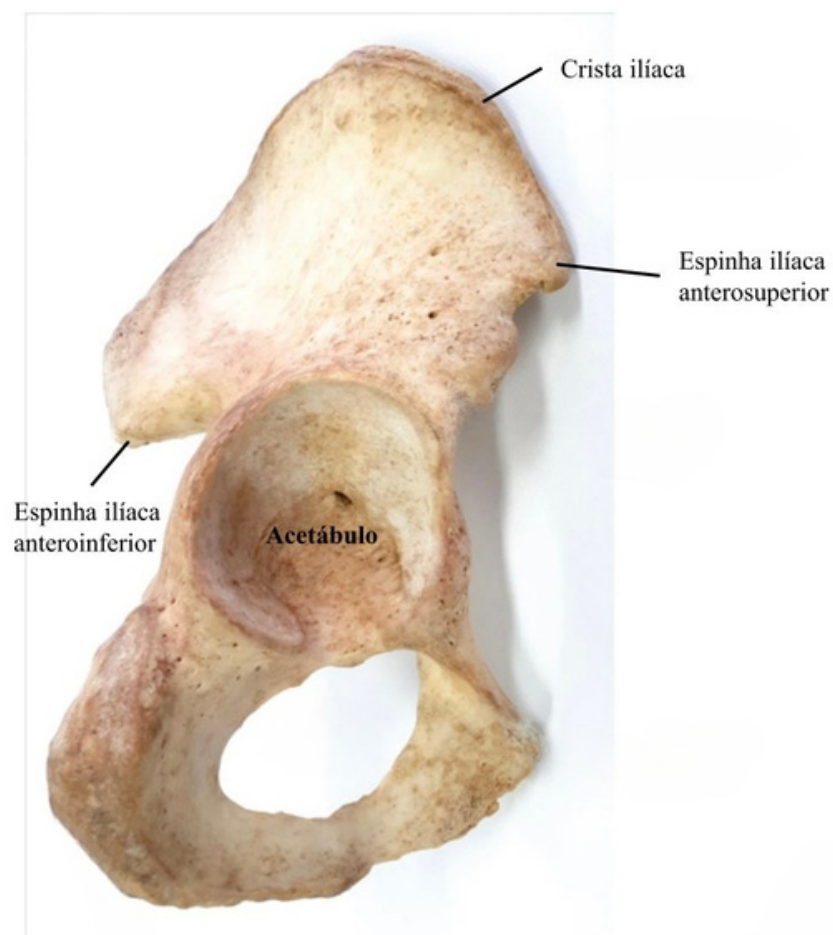

Sistema Esquelético

Fêmur



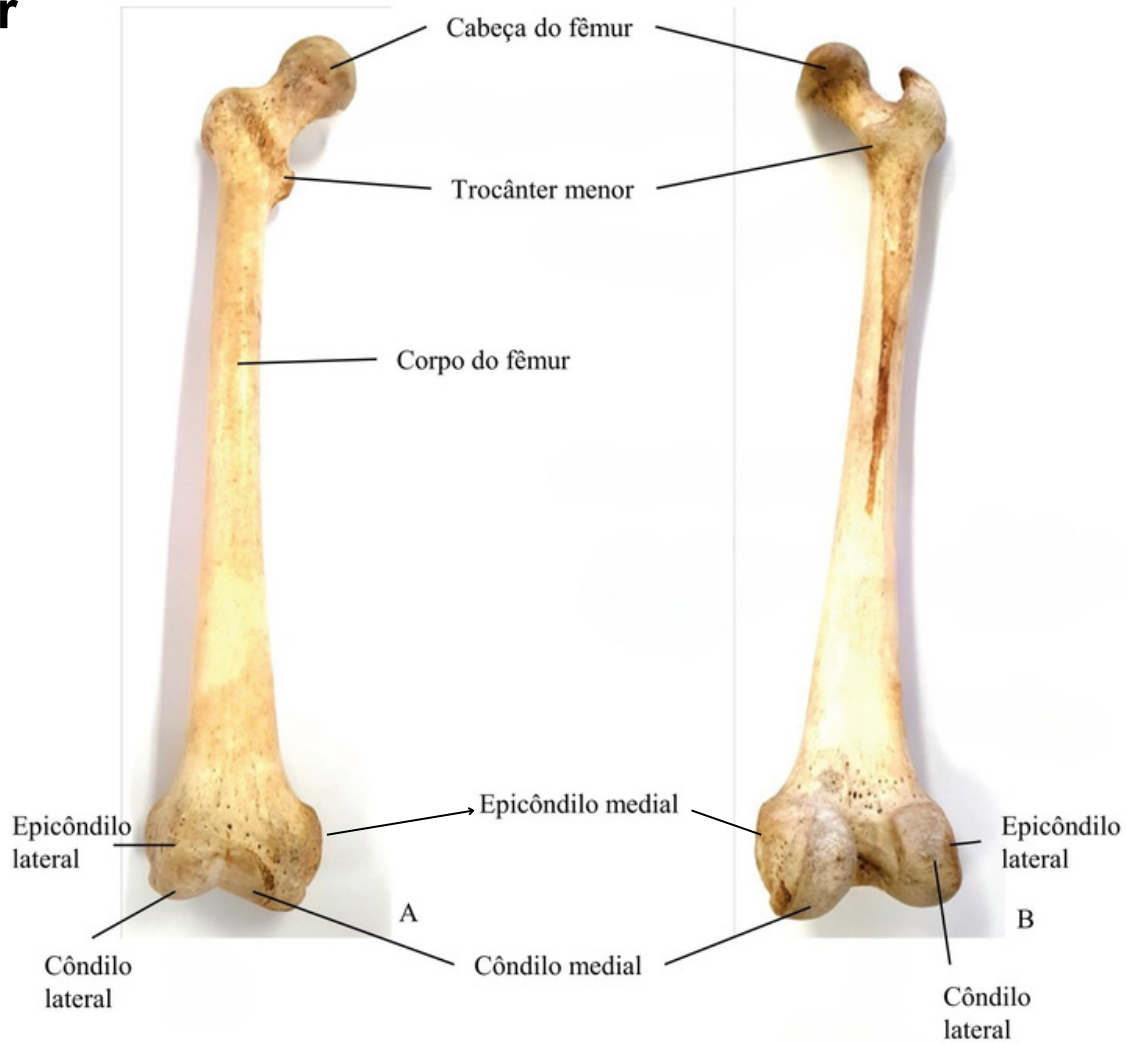

Fíbula



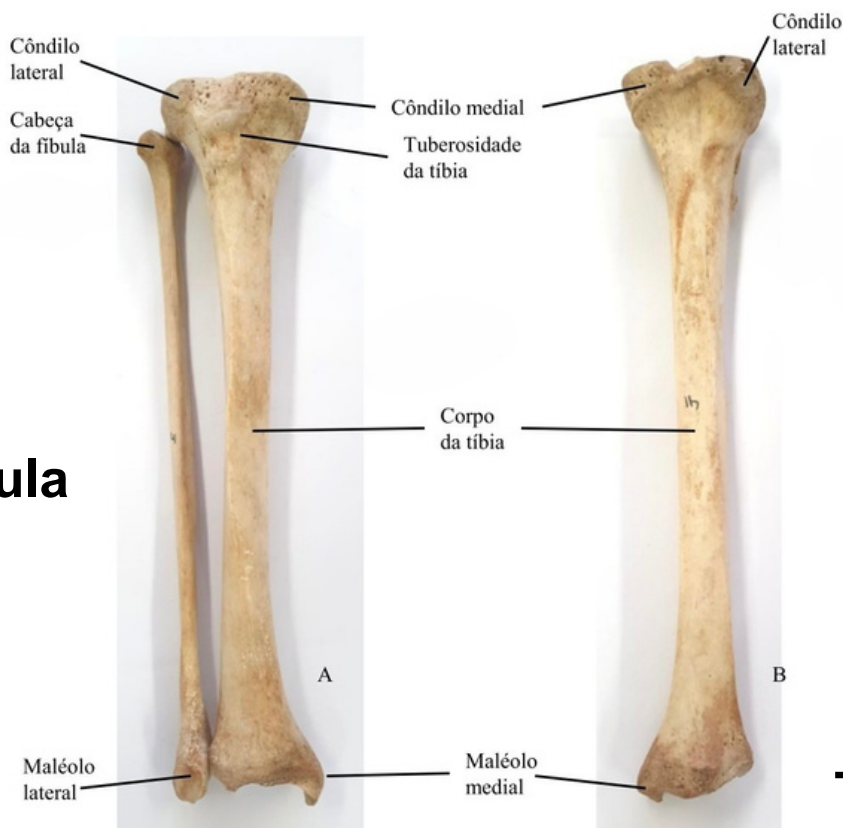

Tíbia

Sistema Esquelético

Patela



Rótula ou patela.

Pé

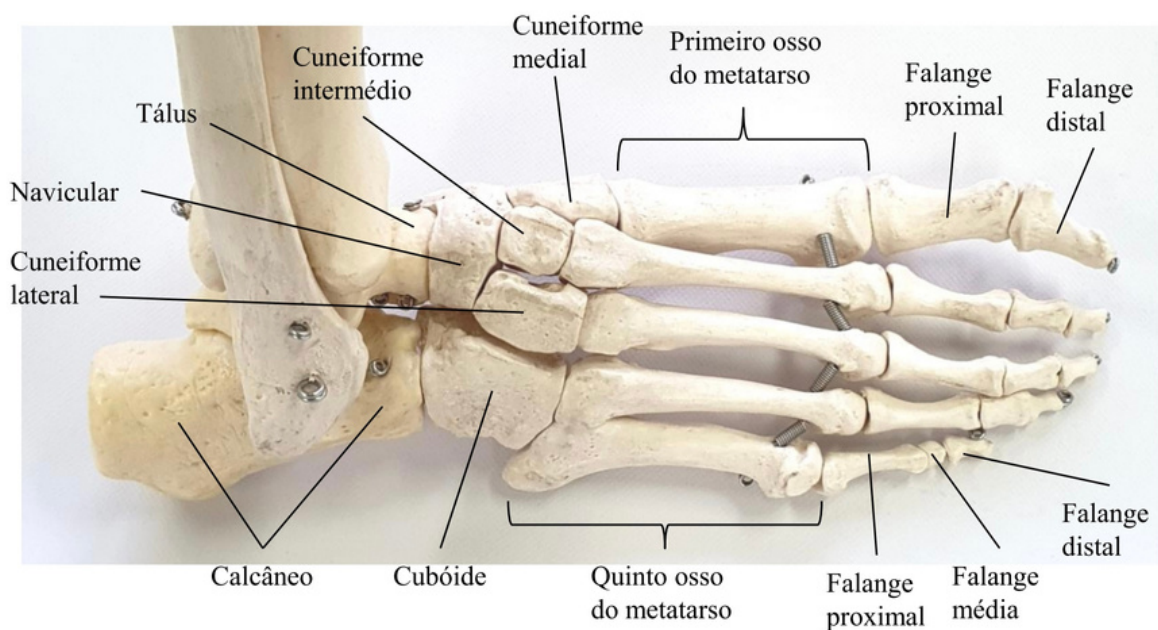

Fig. 3.29: Pé ósseo direito.

Sistema Articular

Articulação do joelho



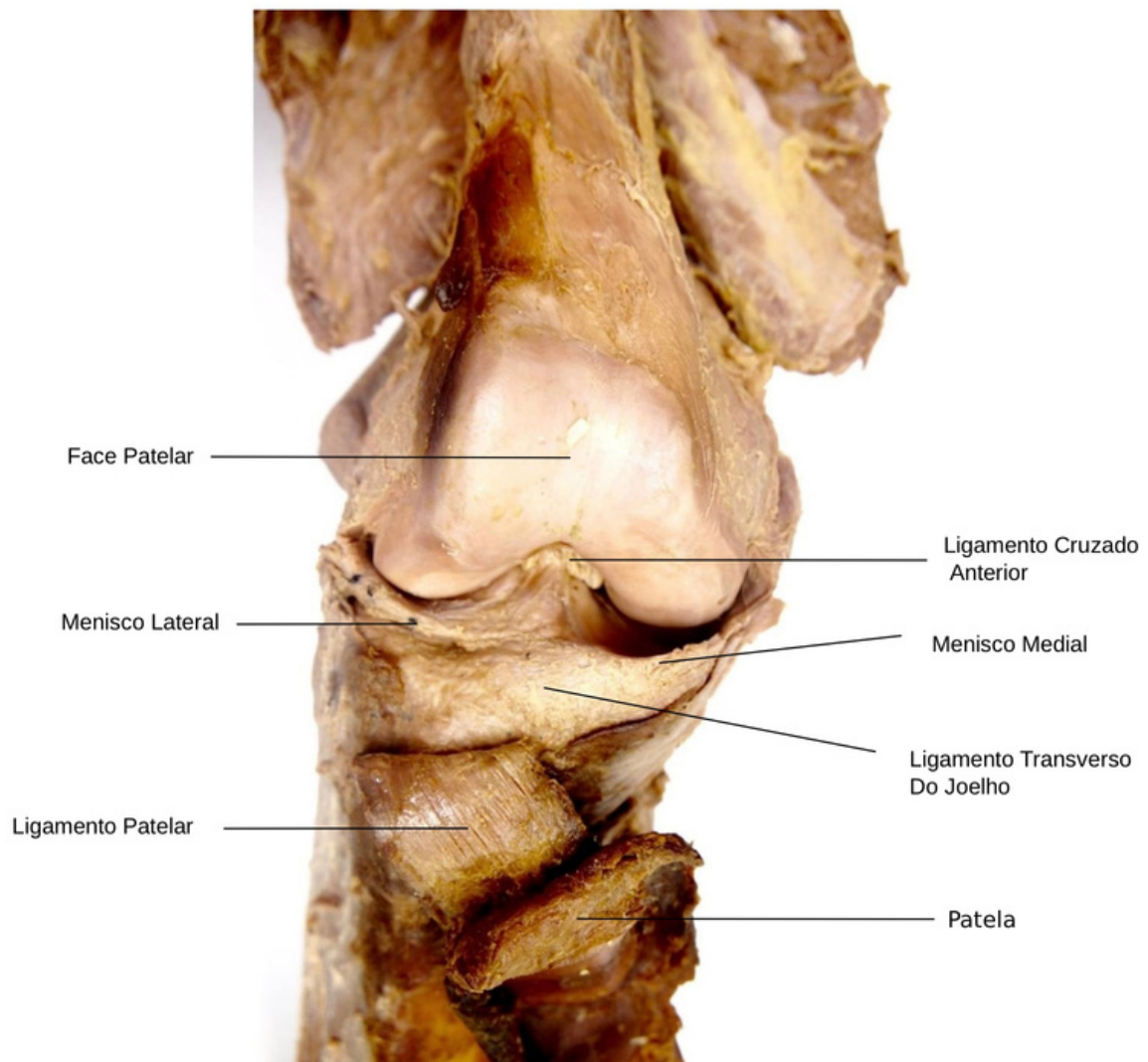

Estruturas do joelho direito; vista anterior.

Sistema Articular

Articulação do joelho

Ligamento poplíteo
oblíquo

Ligamento poplíteo
arqueado

Pata Anserina
(Inserção dos Mm.
semitendíneo, grácil e
sartório)



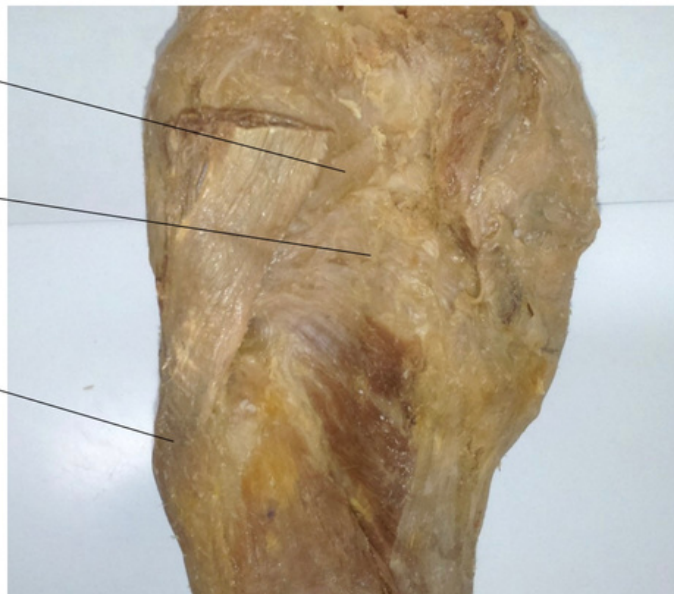

Ligamentos extra-capsulares do joelho; vista posterior.



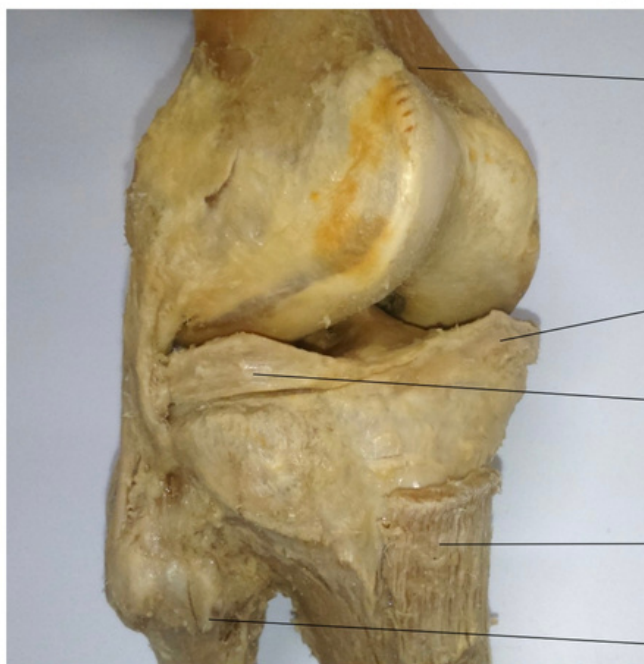

Fêmur

Menisco medial

Menisco lateral

Tíbia

Fíbula

Sistema Articular

Articulação do joelho



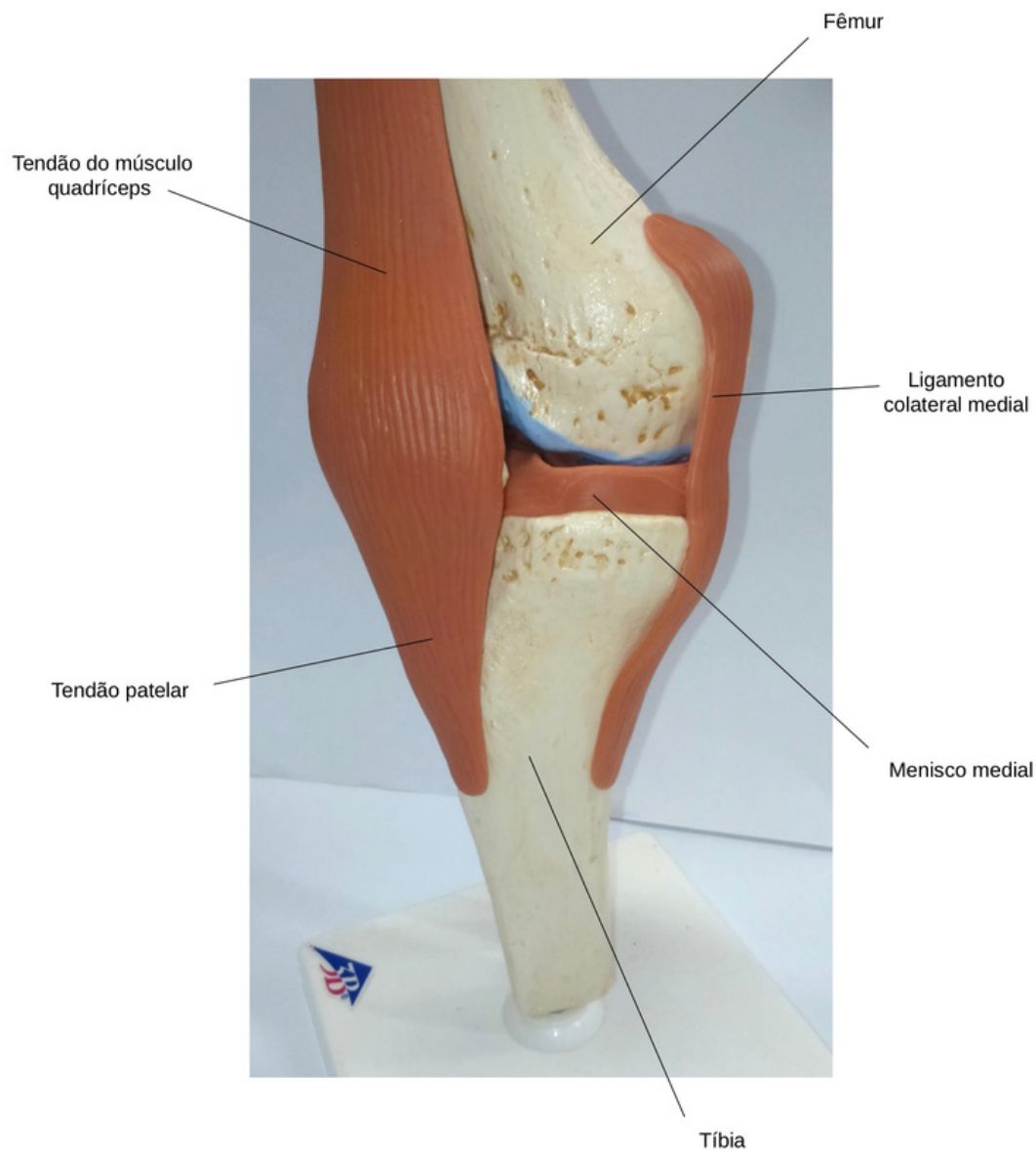

Joelho direito; vista ântero-medial.

Sistema Articular

Articulação do joelho



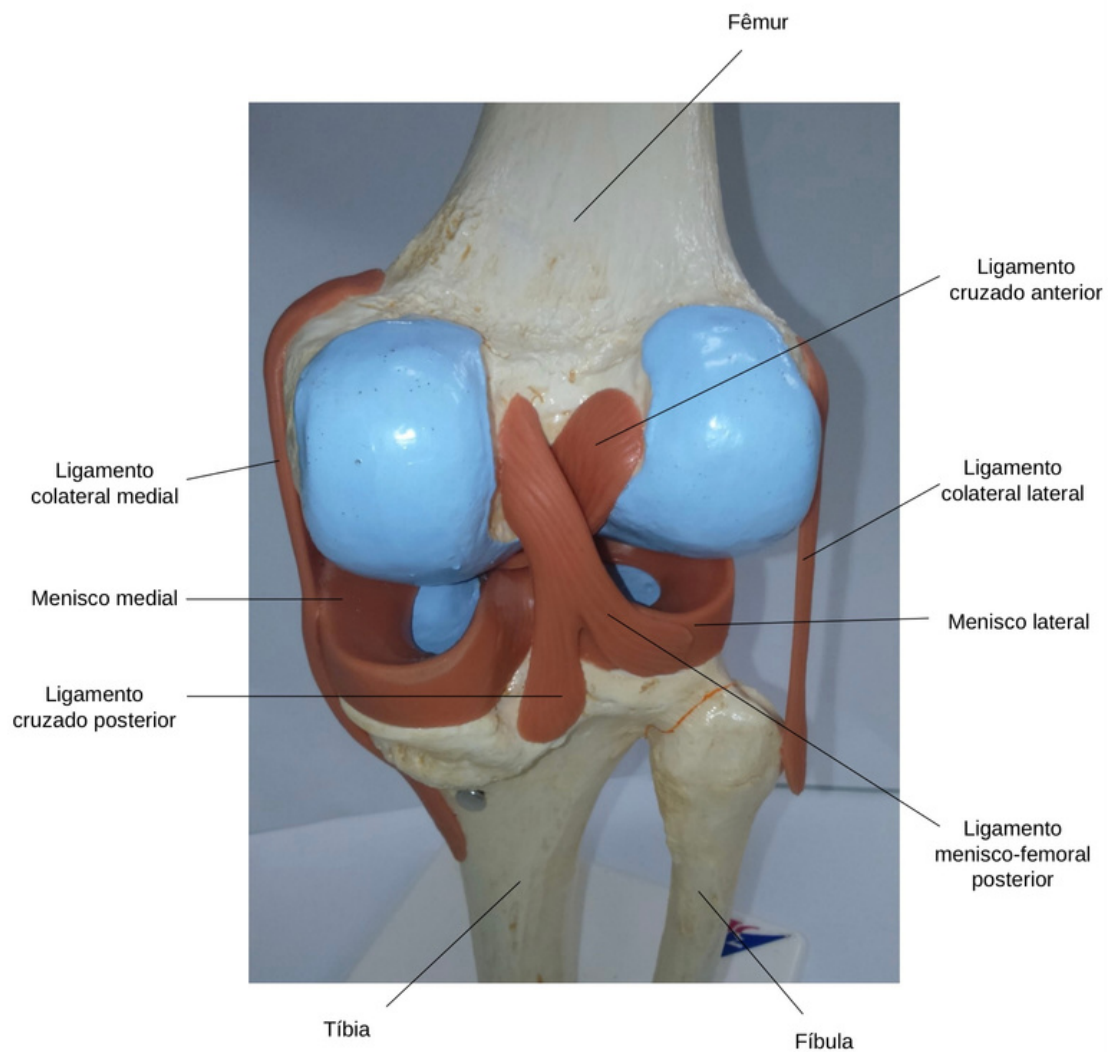

Joelho direito; vista posterior.

Sistema Articular

Articulação do joelho



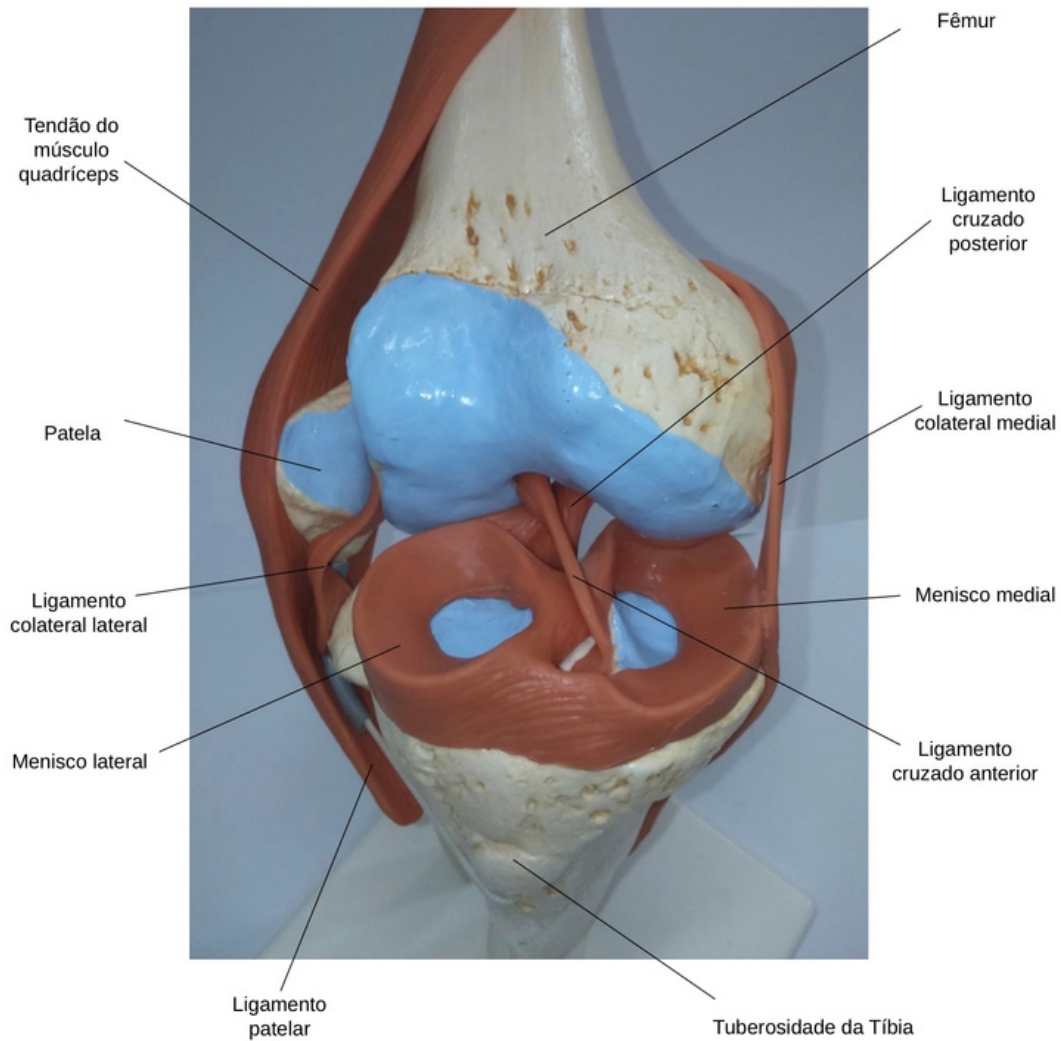

Joelho direito; vista anterior com lateralização da patela e seus ligamentos.

Sistema Articular

Articulação do Cotovelo



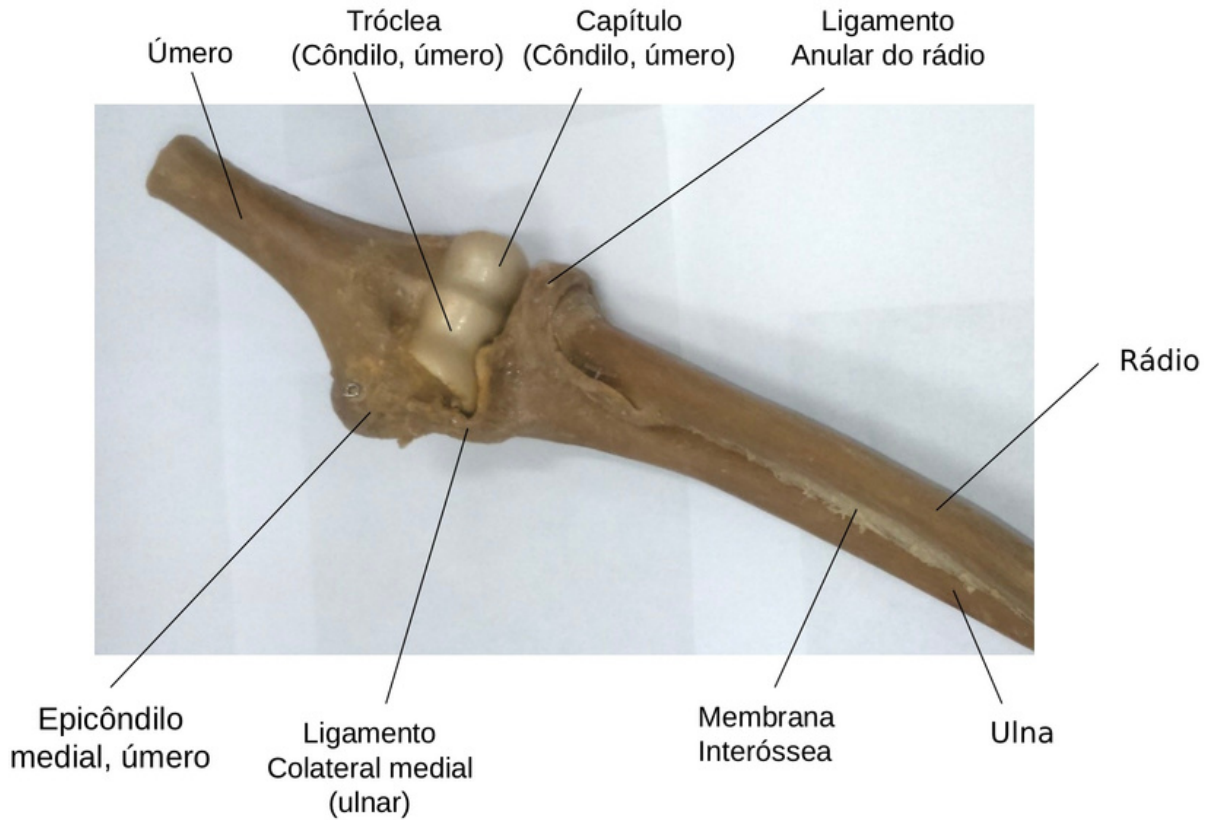

Articulação do cotovelo, vista anterior.



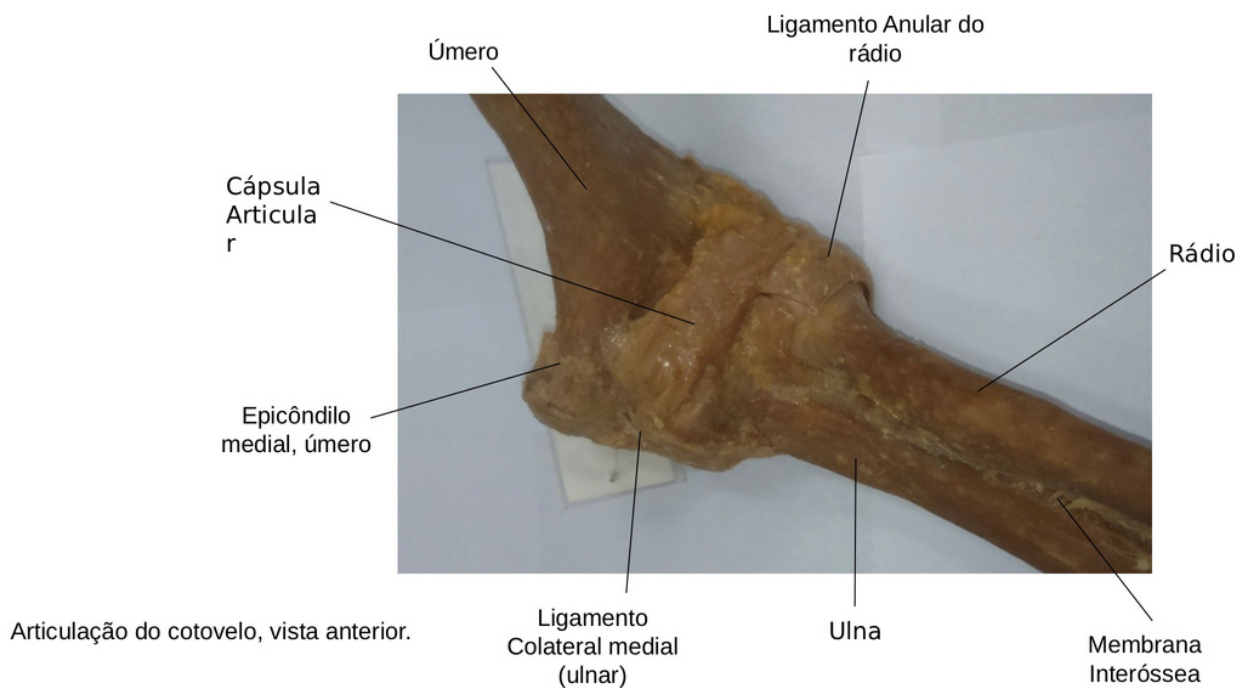

Articulação do cotovelo, vista anterior.

Sistema Articular

Articulação do Cotovelo



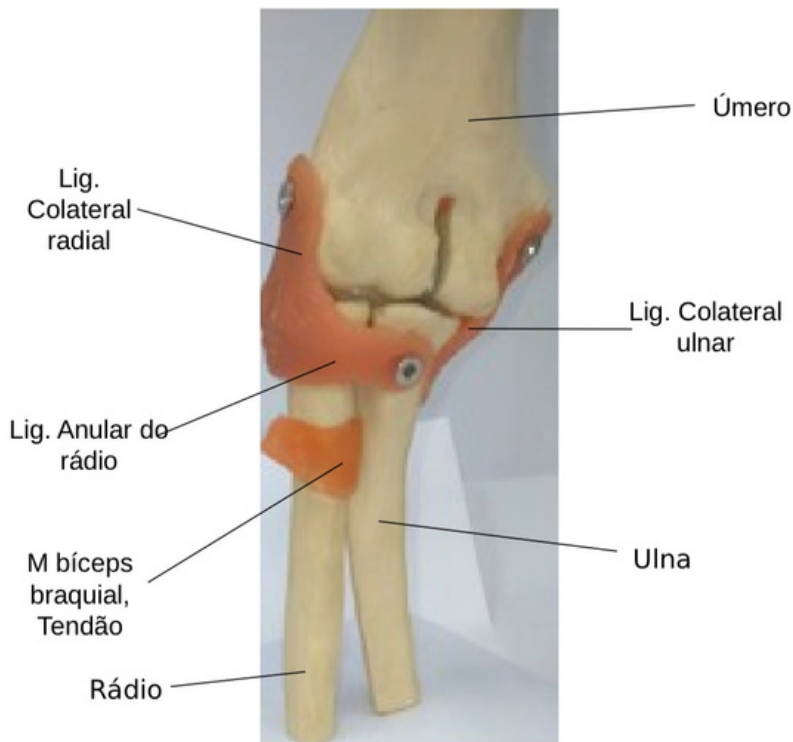

Articulação do cotovelo, vista anterior.



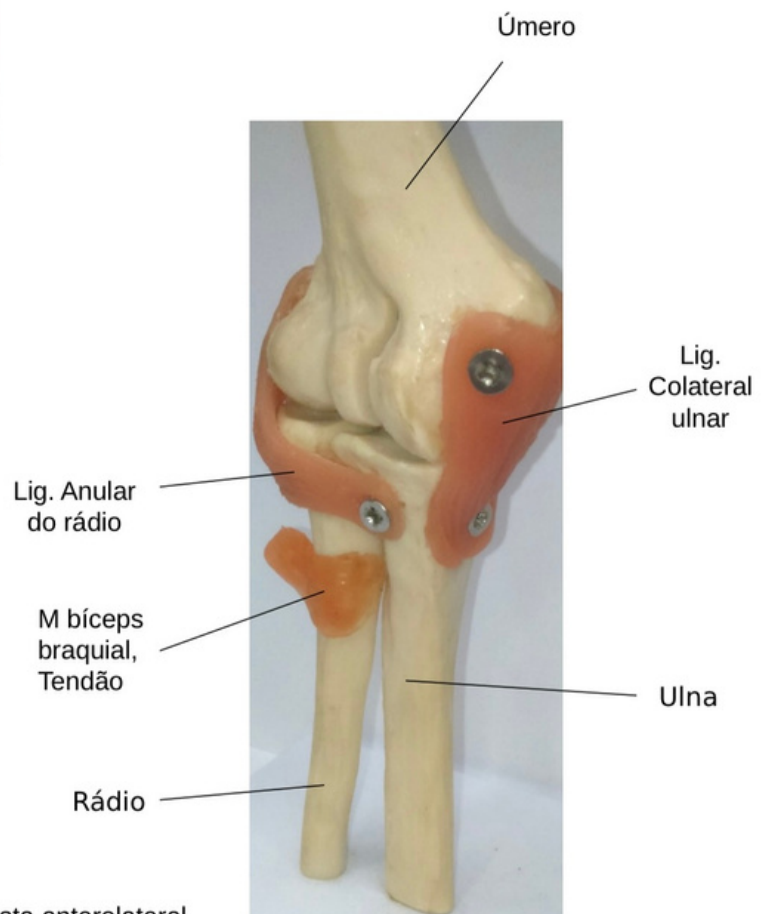

Articulação do cotovelo, vista anterolateral.

Sistema Articular

Articulação do Ombro



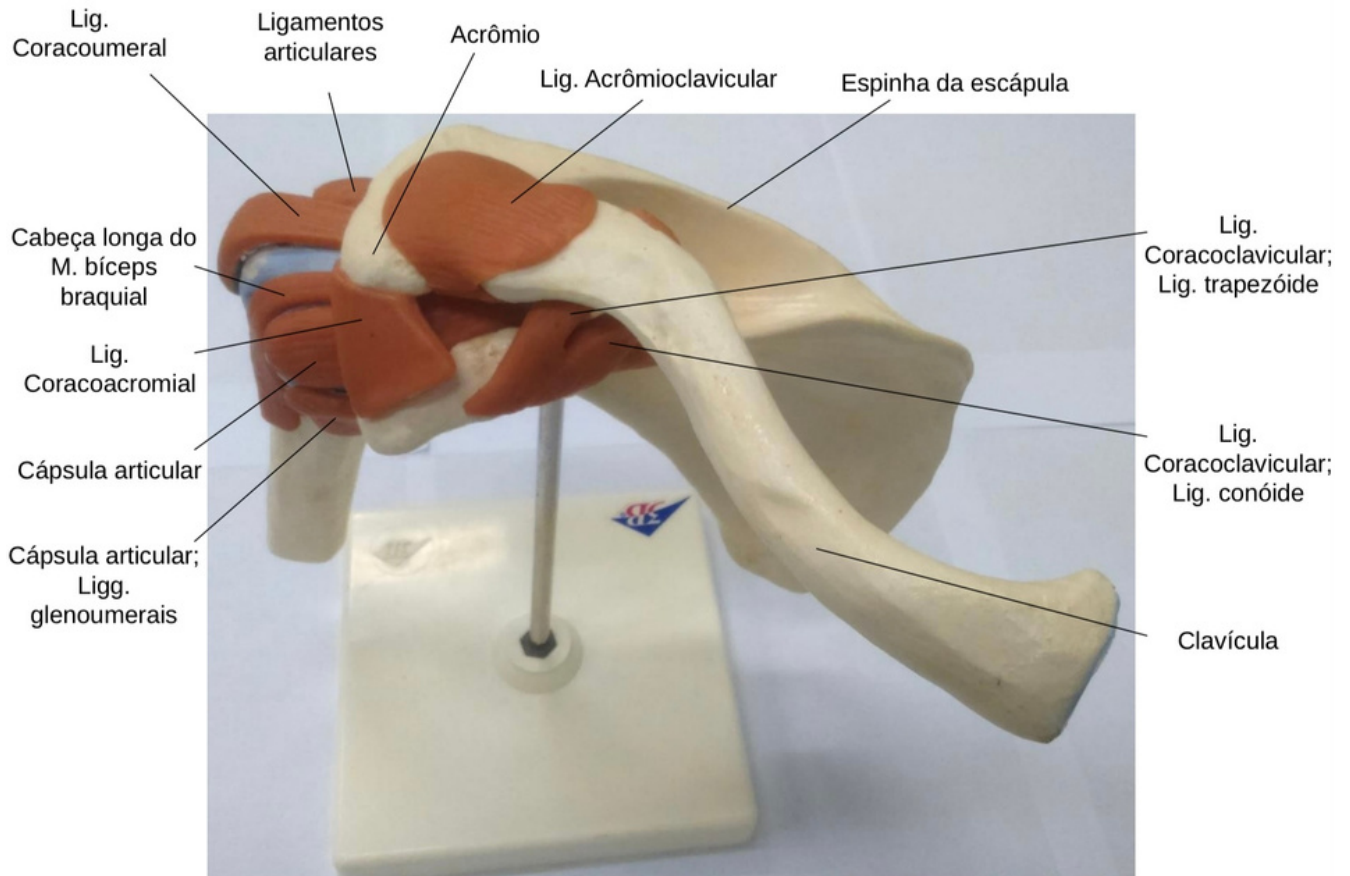

Articulação do ombro direito; vista ântero-superior.

Sistema Articular

Articulação do Ombro



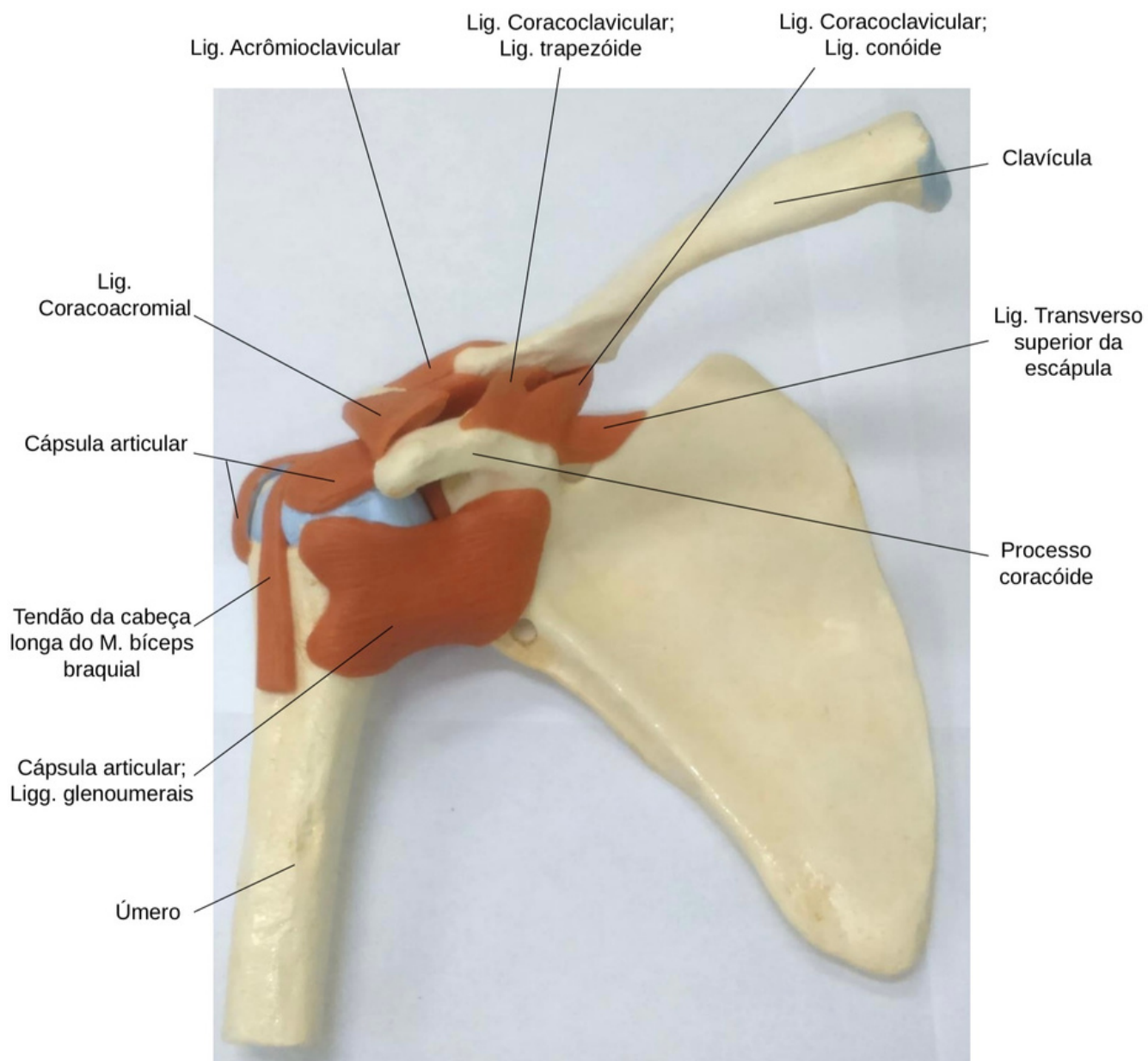

Articulação do ombro direito; vista anterior.

Sistema Articular

Articulação do Quadril



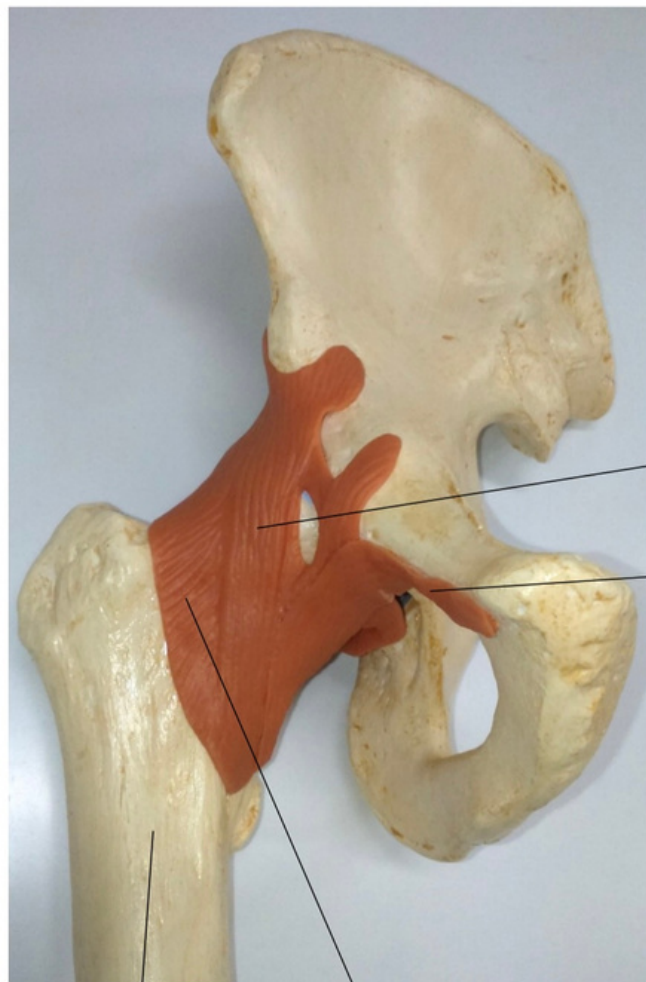

Fêmur

Cápsula articular

Articulação do quadril; vista anterior.

Ligamento ileofemoral

Ligamento pubofemoral

Asa do ílio

Ligamento ileofemoral



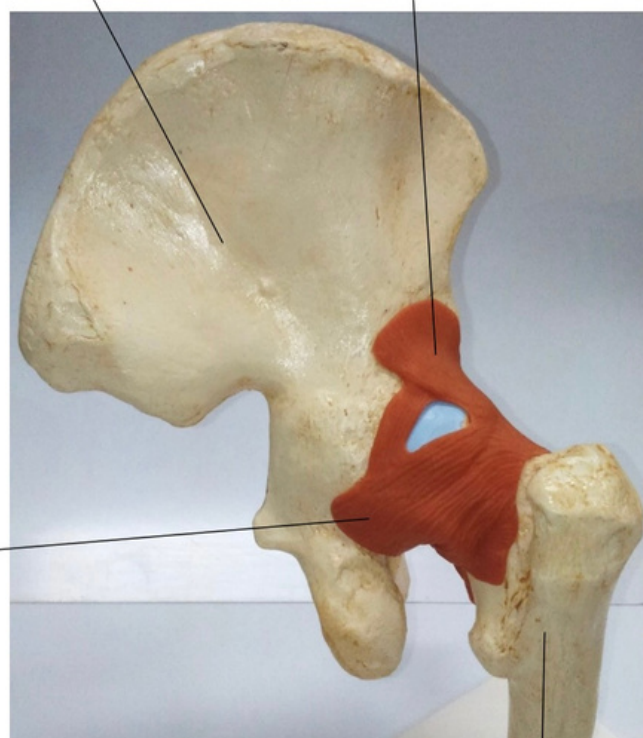

Ligamento ísquiofemoral

Fêmur

Articulação do quadril; vista posterior.