MUSCULOS DO ESQUELETO APENDICULAR MEMBRO SUPERIOR

➤ Ombro



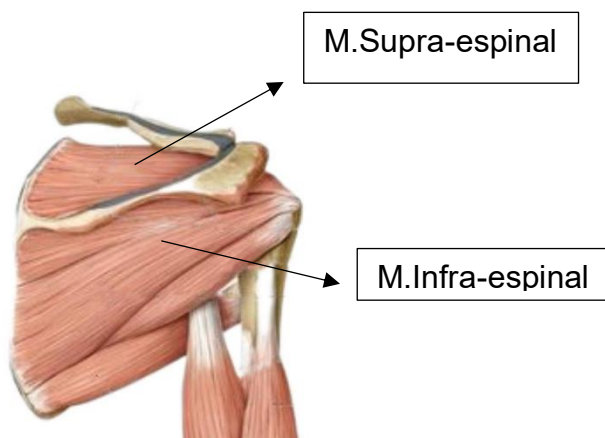

*vista posterior

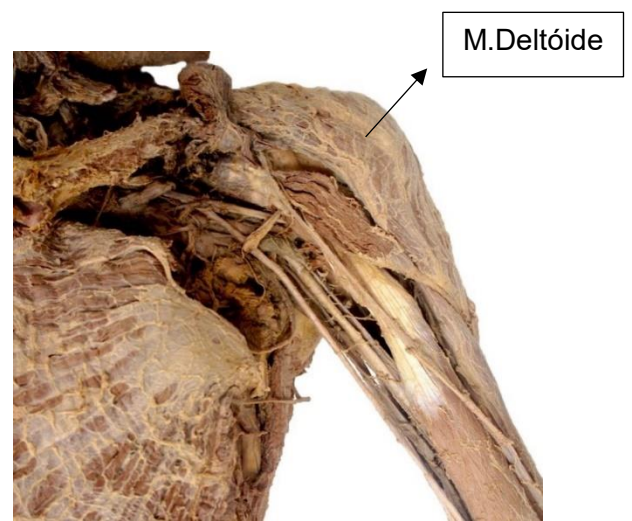

*vista anterior

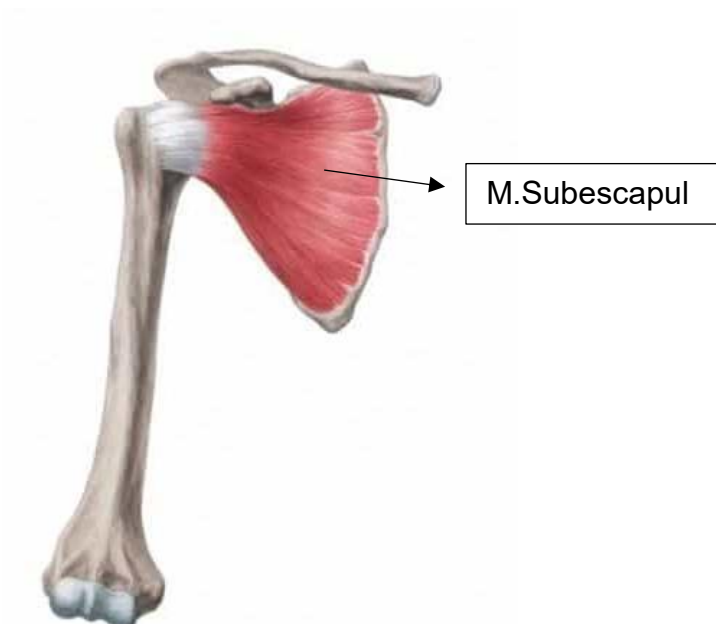

*vista anterior

➤ **Braço**

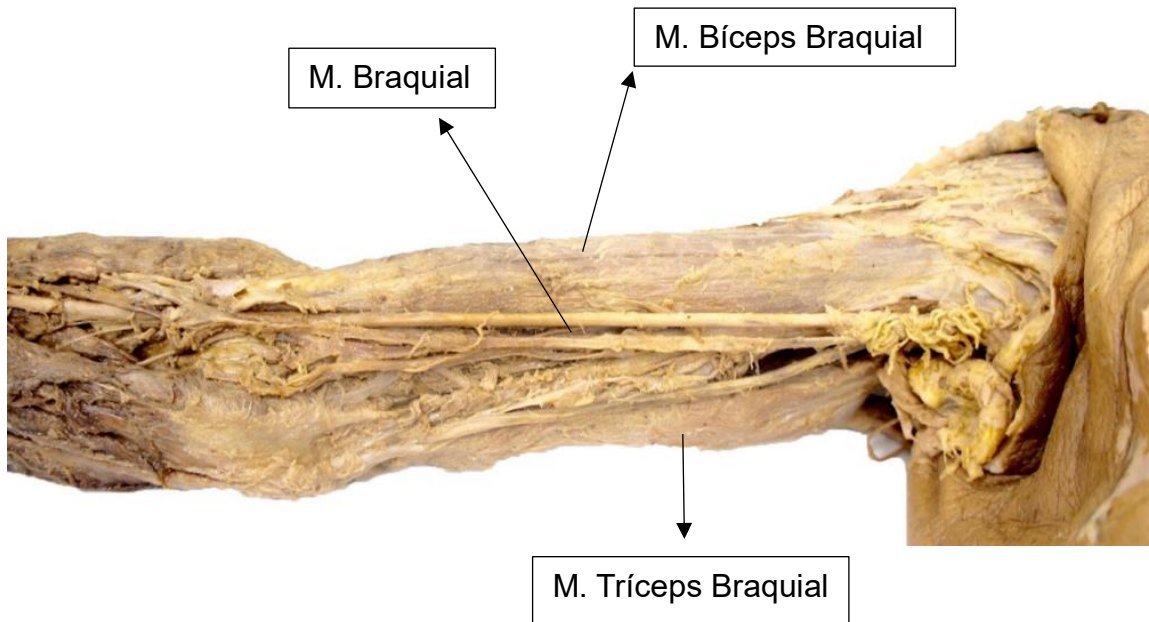

*vista anterior

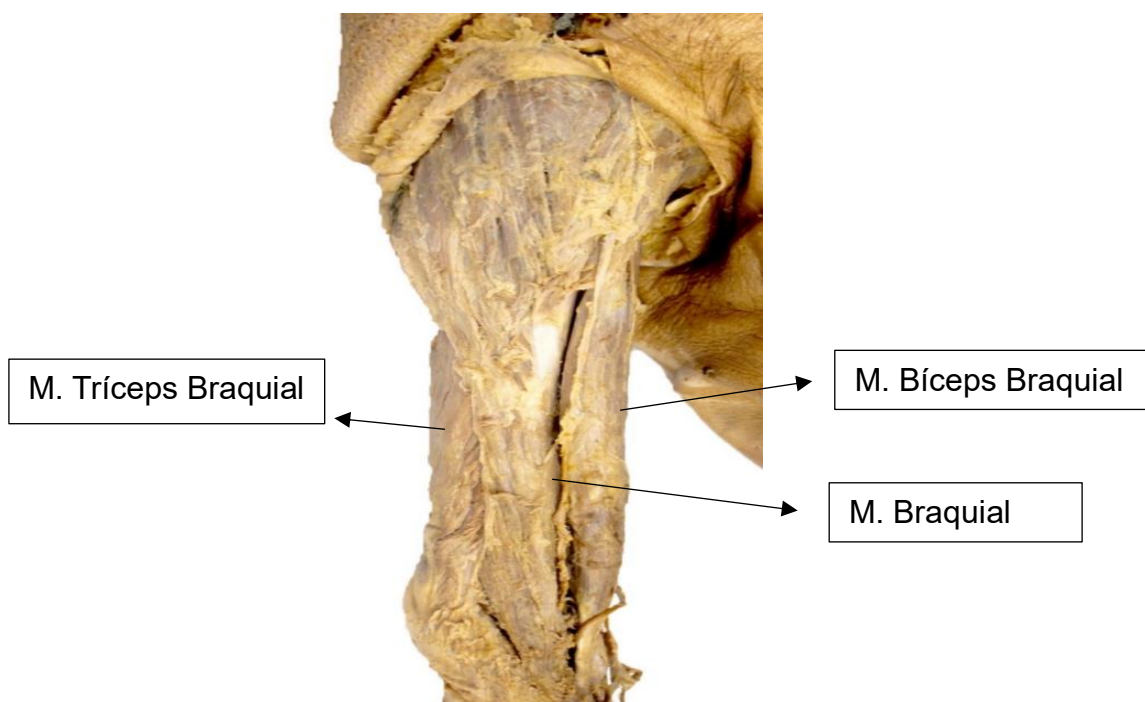

*vista lateral

➤ Antebraço



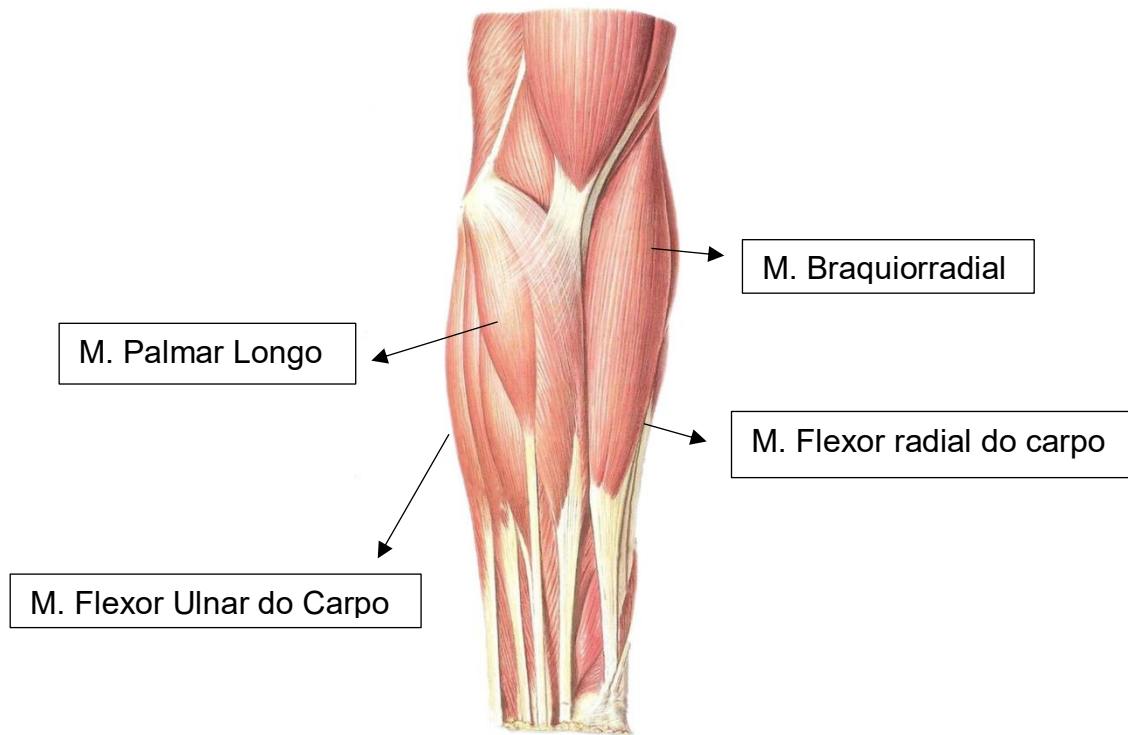

*vista anterior



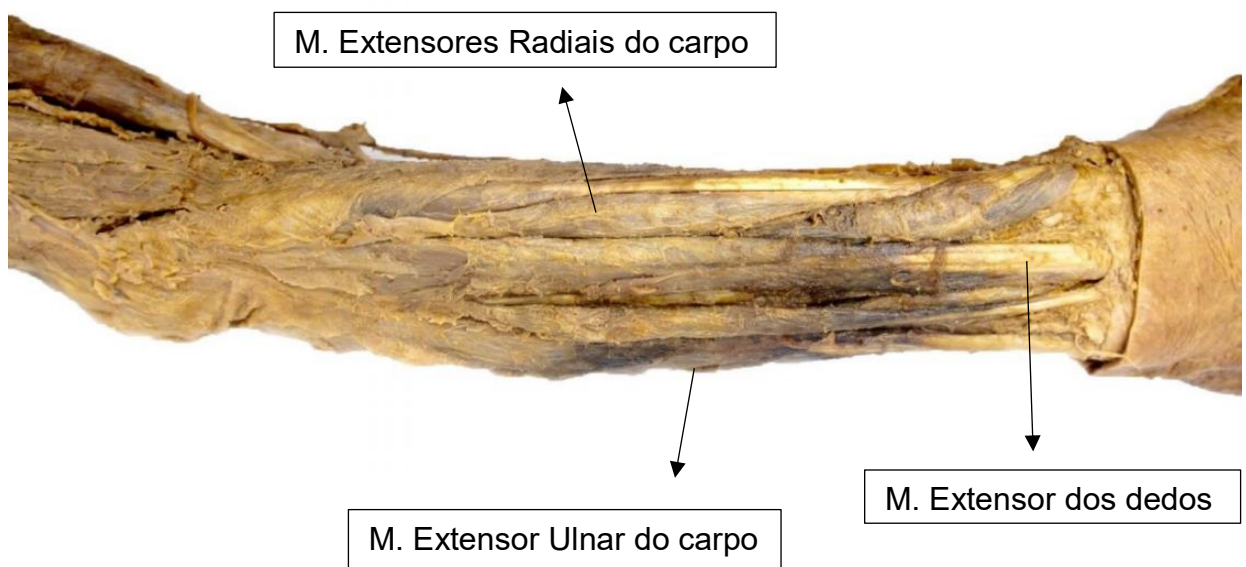

*vista posterior

MEMBRO INFERIOR

➤ Quadril



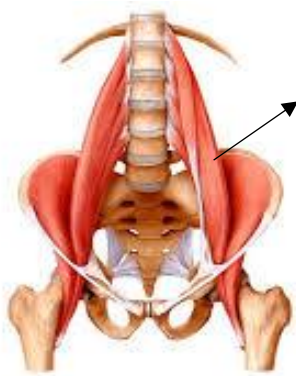

*vista anterior

M. Psoas maior



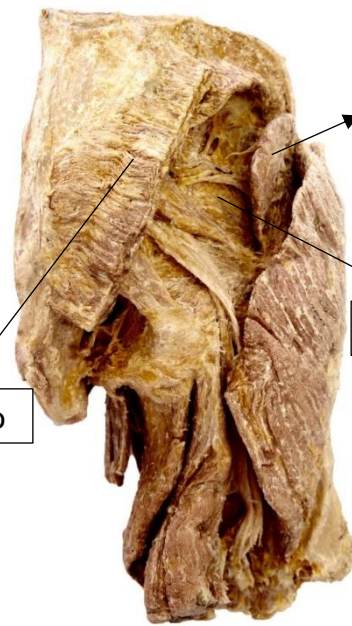

M. Glúteo médio

M. Glúteo mínimo

M. Glúteo máximo

*vista posterior



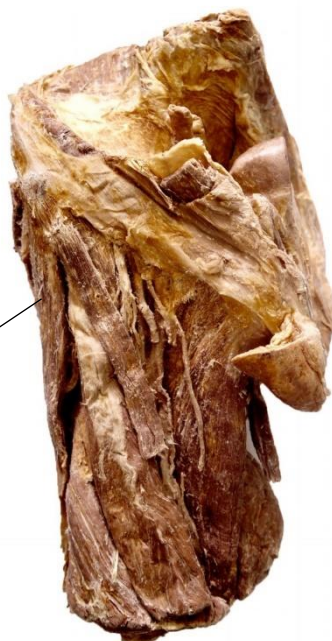

M. Tensor da fáscia lata

*vista anterior

➤ **Coxa**

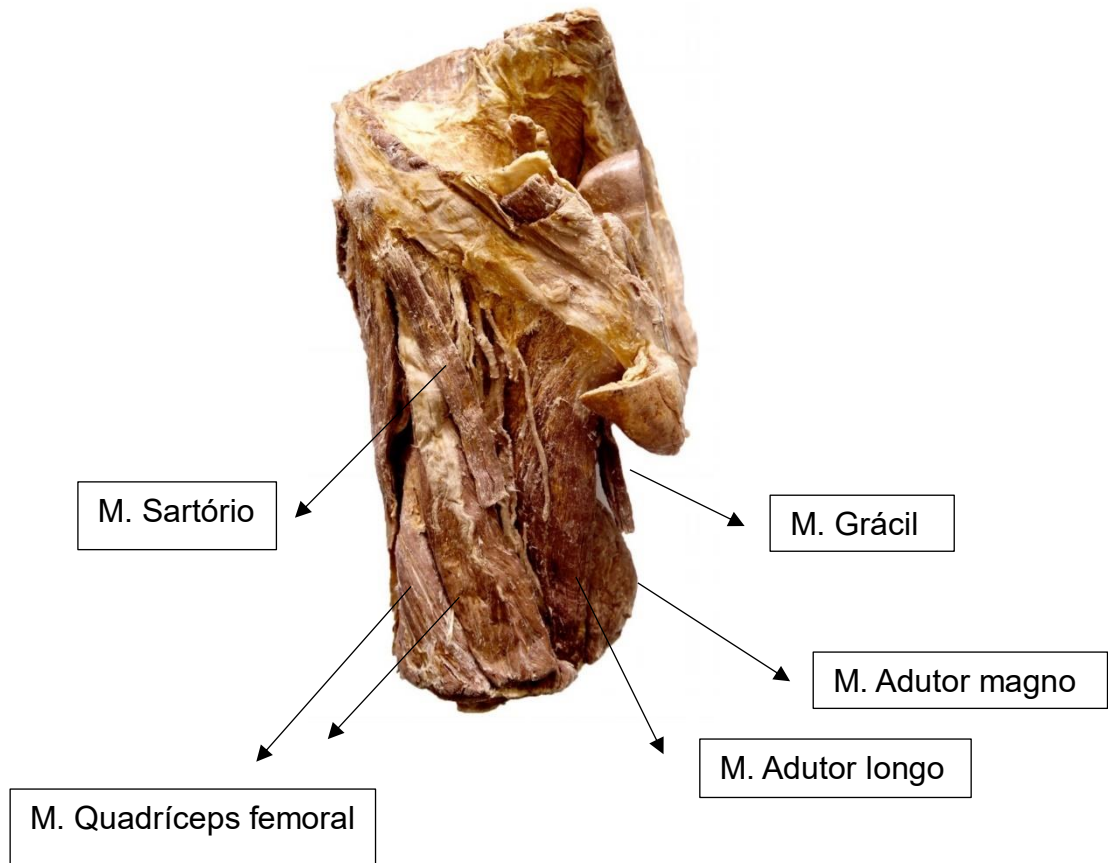

*vista anterior

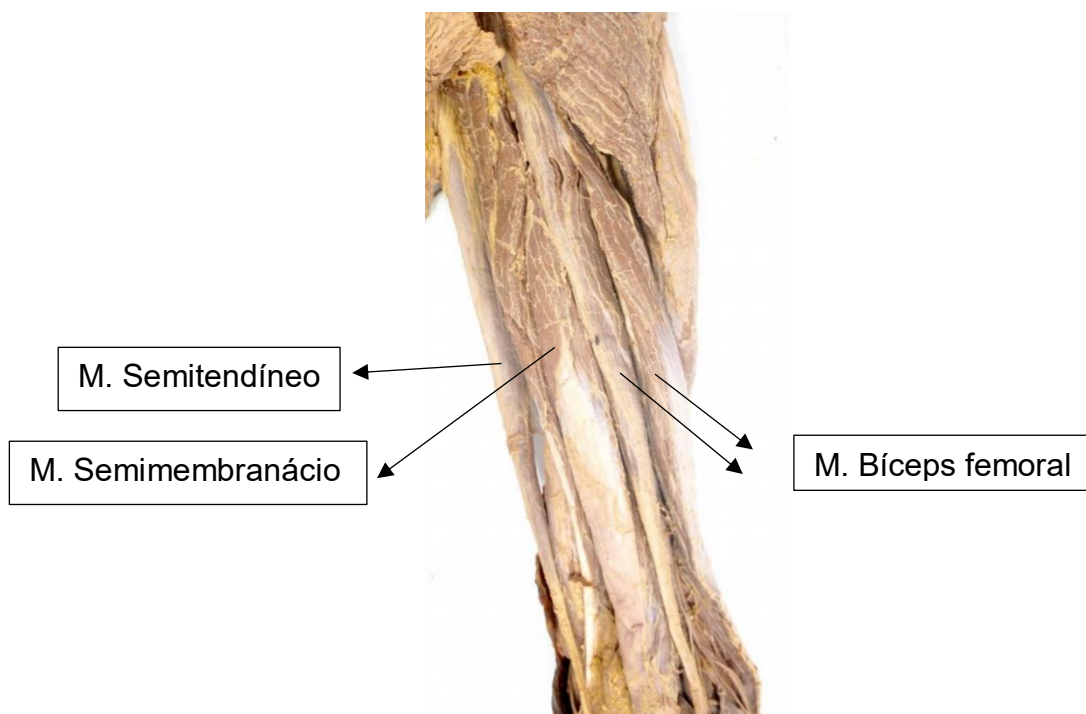

*vista posterior

➤ **Perna**



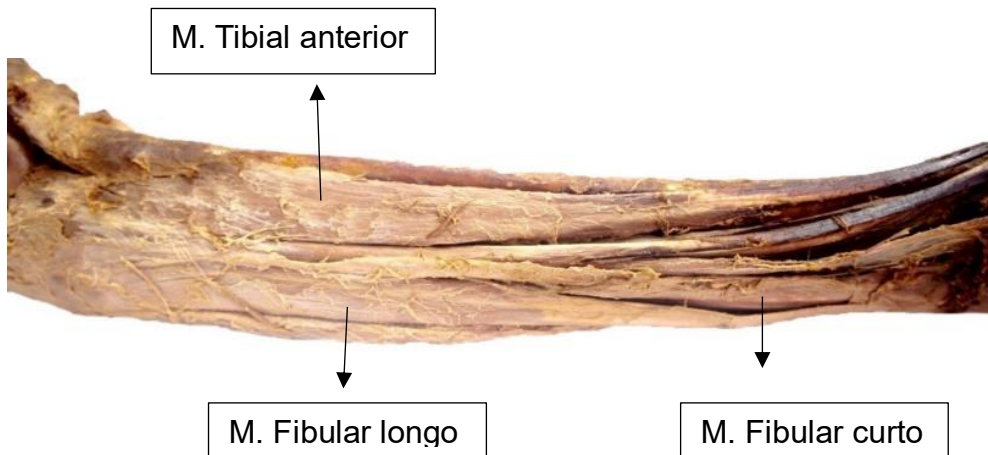

*vista posterior



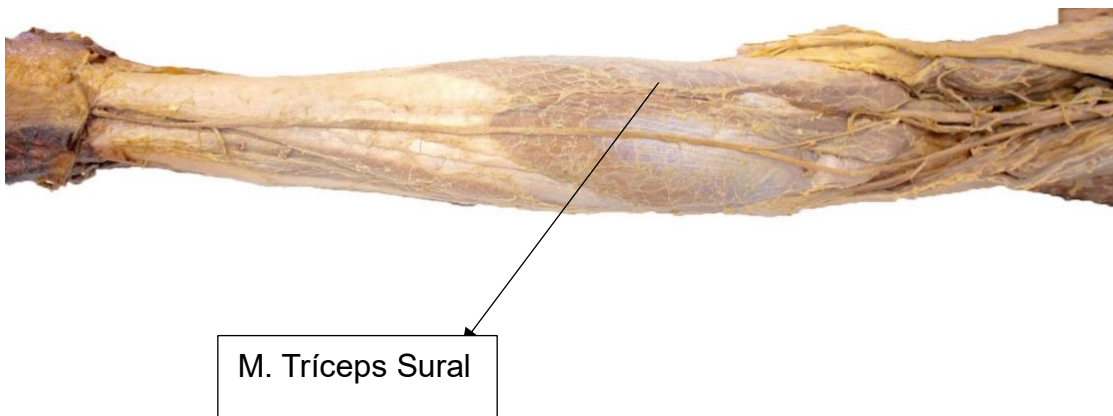

*vista posterior

MUSCULOS DO ESQUELETO AXIAL

➤ Músculos da expressão facial

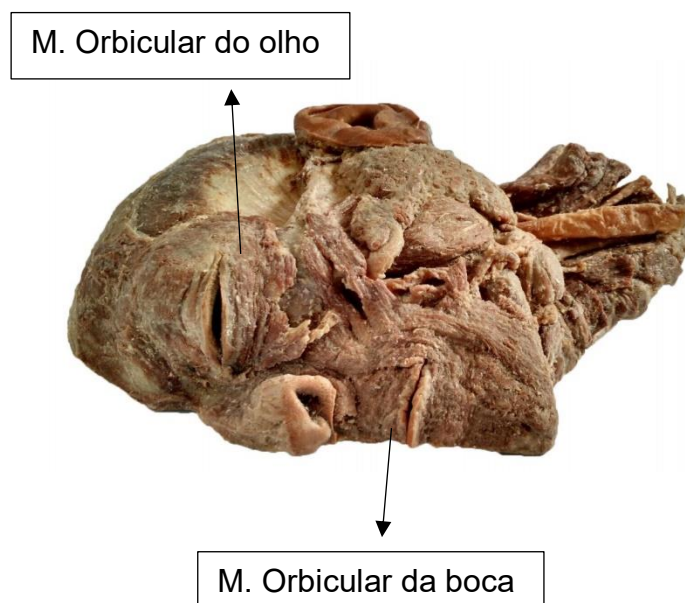

*vista anterior

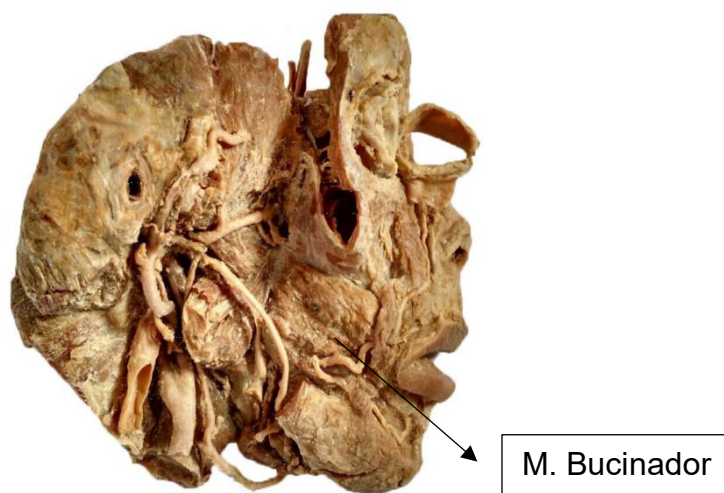

*vista lateral direita

➤ **Músculos da mastigação**



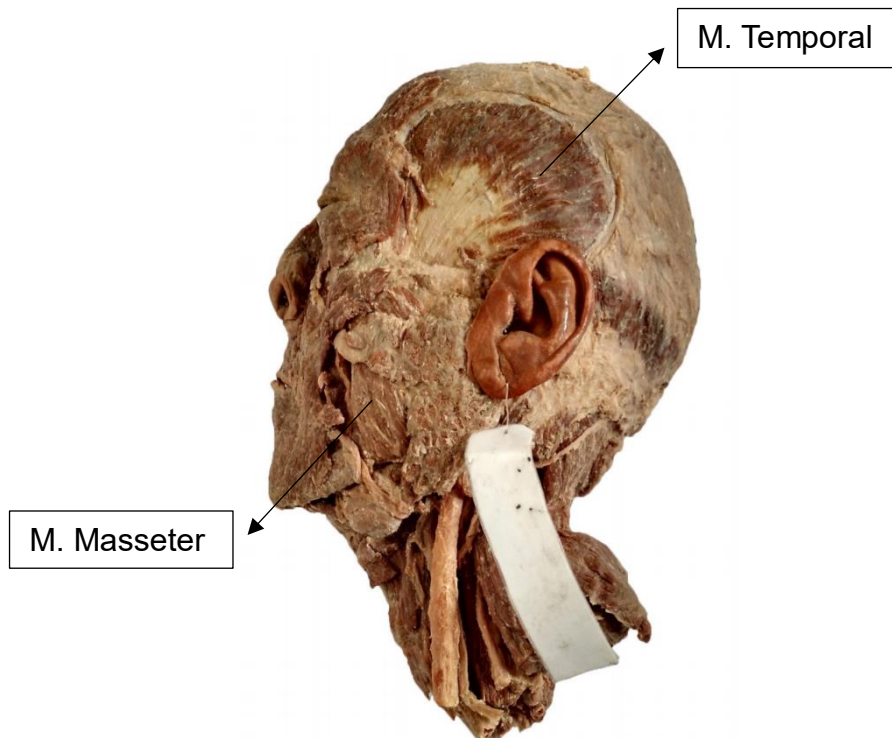

➤ **Músculos do pescoço**

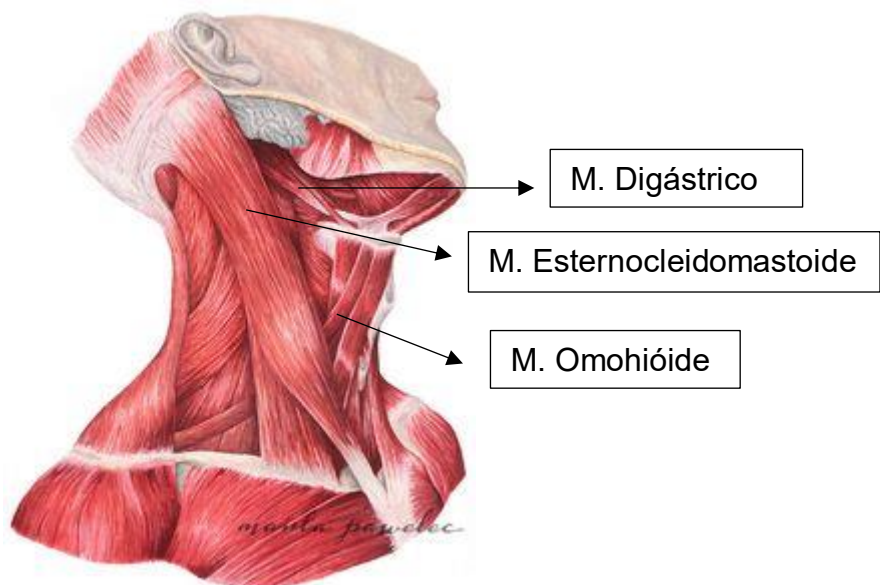

➤ **Músculo do tórax**



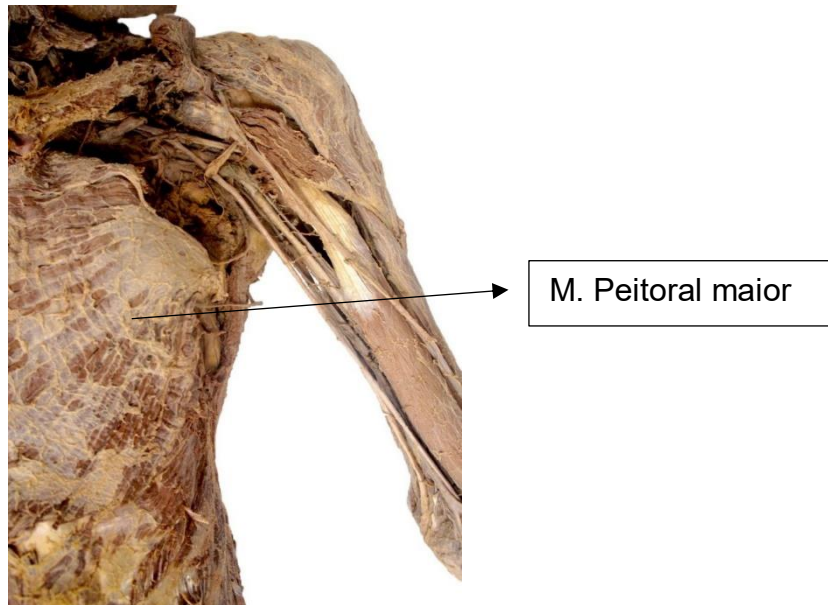

*vista anterior

➤ **Músculos do abdome**

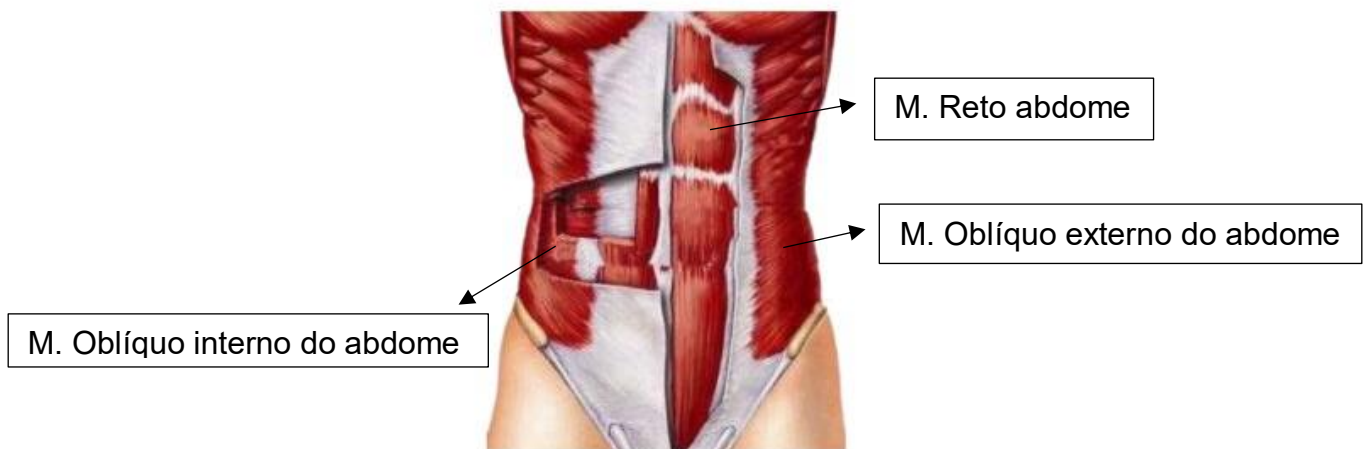

*vista anterior

➤ **Músculos do dorso**



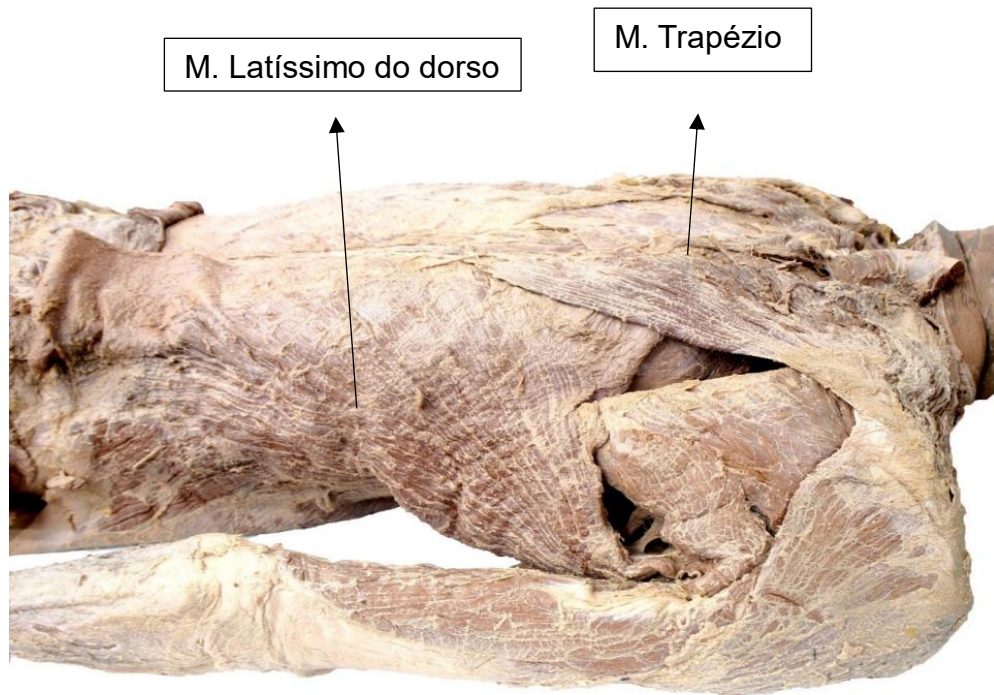

*vista póstero-lateral



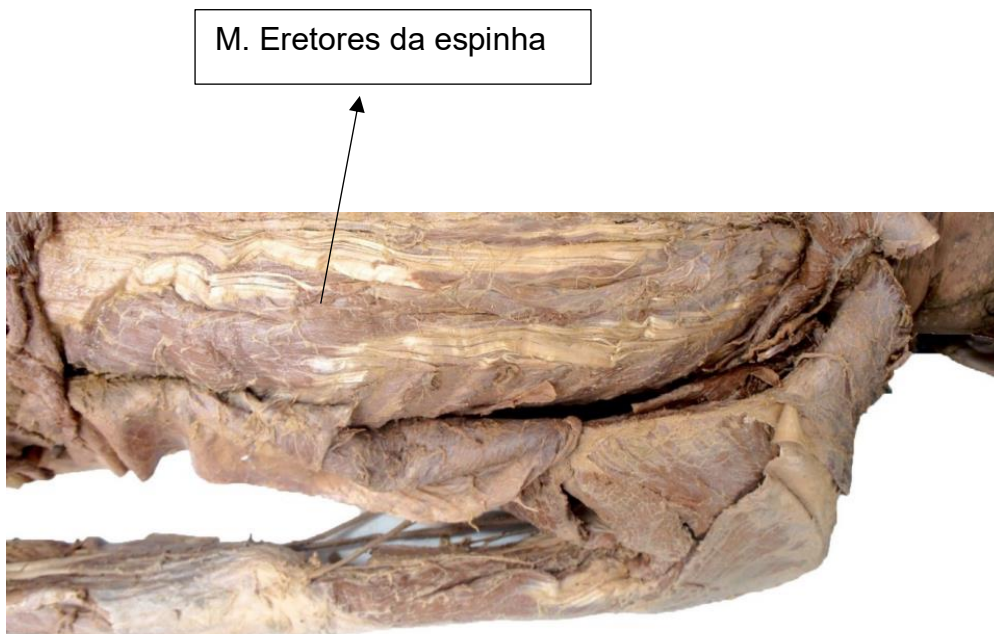

*vista posterior